



A Study on the Correlation between the Expression of a Cysteine Protease, Cathepsin L, and its Inhibitor, Cystatin A, in Oral Lichen Planus

Sineepat Talungchit¹, Nantreda Pongpanich², Pimporn Jirawechwongsakul¹, Worawalun Hirunwidchayarat¹ and Patraya Taebunpakul^{1,*}

¹Department of Oral Surgery and Oral Medicine, Faculty of Dentistry, Srinakharinwirot University, Bangkok, Thailand

²Dental Division, Military Medical Office of Royal Thai Armed Forces Headquarters, Bangkok, Thailand

Abstract:

Background: Cathepsin L (Cat-L), a cysteine protease, and cystatin A (Cys-A), a cysteine protease inhibitor, are known to be involved in Oral Lichen Planus (OLP). The imbalance in expression between these two proteins may favor OLP pathogenesis.

Objective: This study aimed to evaluate the correlation between the expression of Cat-L and Cys-A in OLP.

Methods: Thirty specimens of OLP and 30 specimens of normal tissue were used for immunohistochemistry. The pattern of cell staining, number of positive cells, and cell staining intensity were recorded. An Immunoreactive Score (IRS) was also assigned.

Results: Cat-L and Cys-A were found in all OLP specimens. In the control group, Cat-L and Cys-A were demonstrated in 83.33% and 96.67% of cases, respectively. Cat-L was primarily seen in the stratum basale in the OLP and control groups. In contrast, Cys-A expression was seen in the whole epithelium in both groups, and the intensity was lowest in the stratum basale. The percentage of positive cells, score of positive cells, staining intensity, and IRS of Cat-L and Cys-A were significantly higher in OLP than in control specimens ($p < 0.05$). Interestingly, a positive correlation between Cat-L and Cys-A was found in the control group but not in the OLP group.

Conclusion: The expressions of Cat-L and Cys-A were significantly higher in OLP tissues compared to normal tissues. The alterations in expression of the Cat-L cysteine protease and its Cys-A inhibitor in OLP may indicate that these two proteins play a role in the pathogenesis of OLP.

Keywords: Cathepsin L, Cystatin A, Cysteine protease, Cysteine protease inhibitor, Immunohistochemistry, Oral lichen planus.

© 2024 The Author(s). Published by Bentham Open.

This is an open access article distributed under the terms of the Creative Commons Attribution 4.0 International Public License (CC-BY 4.0), a copy of which is available at: <https://creativecommons.org/licenses/by/4.0/legalcode>. This license permits unrestricted use, distribution, and reproduction in any medium, provided the original author and source are credited.

*Address correspondence to this author at the Department of Oral Surgery and Oral Medicine, Faculty of Dentistry, Srinakharinwirot University, 114 Sukhumvit 23, Wattana, Bangkok, 10110 Thailand; Tel: +662-6495000; Ext.15063; E-mail: pathraya@g.swu.ac.th

Cite as: Talungchit S, Pongpanich N, Jirawechwongsakul P, Hirunwidchayarat W, Taebunpakul P. A Study on the Correlation between the Expression of a Cysteine Protease, Cathepsin L, and its Inhibitor, Cystatin A, in Oral Lichen Planus. *Open Dent J*, 2024; 18: e18742106301039. <http://dx.doi.org/10.2174/0118742106301039240520093732>



CrossMark

Received: December 28, 2023

Revised: April 08, 2024

Accepted: April 27, 2024

Published: ?? ??, 2024



Send Orders for Reprints to reprints@benthamscience.net

1. INTRODUCTION

Oral Lichen Planus (OLP) is a common chronic mucocutaneous inflammatory disease that affects 1-2% of the population [1]. It is found mostly in middle-aged

female patients [2]. Clinically, OLP presents as red and white lesions that can cause varying degrees of oral discomfort. The histology of OLP is characterized by a dense, band-like subepithelial lymphocytic infiltration, degeneration of basal keratinocytes, and disruption of the

basement membrane. The etiology and pathogenesis of OLP are not clearly understood, but some evidence points out that immunological processes, such as cell-mediated immune responses, play a role [2]. Previous research has suggested that OLP is primarily a T-lymphocyte-mediated disease, with CD4+ lymphocytes being the most common type of T-lymphocyte in the subepithelial area, and is triggered by antigens associated with Major Histocompatibility Complex (MHC) class II expressed by Langerhans cells or keratinocytes. The CD4+ lymphocyte then activates the CD8+ lymphocyte to perform apoptotic activity [3]. Non-specific immune responses, such as the activity of mast cells and many chemokines in OLP, have also been shown to play a role in pathogenesis [2].

Cathepsin L (Cat-L) is a lysosomal cysteine protease that participates in inflammatory processes and immune responses, including toll-like receptor signaling pathways, MHC class II-mediated antigen presentation, and generation of natural killer T-cells and CD4+ lymphocytes [4, 5]. Cat-L is upregulated in chronic inflammatory skin diseases, such as atopic dermatitis, psoriasis, lupus erythematosus, cancer, and lichen planus [4, 6, 7]. A previous study suggested that Cat-L is implicated in OLP pathogenesis [7]. Cat-L is regulated by endogenous inhibitors, such as cystatins, thyropins, serpins, and other proteins [5]. Loss of balance in the activity can lead to a pathological condition [5]. Cystatin A (Cys-A) is a cysteine protease inhibitor that forms a tight and reversible covalent bond with Cat-L [8]. Cys-A-conjugated liposome as a drug carrier system has also been shown to target Cat-L [8]. Furthermore, an earlier study revealed Cys-A to be overexpressed in OLP when compared to normal tissues, suggesting the possible role of Cys-A in OLP [9]. Another report investigated the expression of Cat-L and Cys-A in normal skin, seborrheic keratosis, and Squamous Cell Carcinoma (SCC) using Immunohistochemistry (IHC) [10, 11]. The results indicated that in terms of the staining cell intensity of the two enzymes, there was a reverse relationship between the well-differentiated SCC and the undifferentiated SCC. From the aforementioned studies, it is possible that the imbalance of Cat-L and Cys-A is related to the pathogenesis of OLP; however, there has been no study on the correlation between these two proteins in OLP.

Therefore, this study aimed to evaluate the correlation between the expression of Cat-L and Cys-A in OLP by IHC. The results from this study may improve the understanding of the roles of Cat-L and Cys-A in OLP.

2. MATERIALS AND METHODS

2.1. Specimens

The G*-power program was used for sample size calculation, with the study size effect of 0.8 and the power of 0.8 [12]. From the calculation, it was estimated that the sample size used in this study should not be less than 26 per group. In this study, 30 paraffin-embedded specimens from OLP patients were analyzed. OLP was clinically and histopathologically diagnosed in all specimens by oral

medicine specialists and oral pathologists. For the control group, 30 normal tissue specimens were collected during the third molar removal surgery from volunteers who had given written informed consent. The tissue specimens used in this study were fixed in 10% formalin for 24 hours and then histologically processed and embedded into a paraffin block. The paraffin-embedded tissues were from the year 2018-2020.

The research project was approved by the ethical committee for research on human subjects at Srinakharinwirot University with approval number SWUEC-029/2563X.

2.2. Immunohistochemistry (IHC)

The immunohistochemical staining was performed using the EnVision kit (Dako Agilent, California, USA). Briefly, 4 µm-paraffin-embedded specimens were deparaffinized and rehydrated. Antigen retrieval was performed in pH 6.0 citrate buffer by using a microwave method (700 W). Endogenous peroxidase activity blocking was done after cooling the samples down. Following the use of a wash buffer, the specimens were treated with mouse monoclonal cathepsin L antibody (SC-32320, Santa Cruz Biotechnology, Texas, USA) or mouse monoclonal cystatin A antibody (SC-376759, Santa Cruz Biotechnology, Texas, USA) at a concentration of 1:500 and incubated at 4°C overnight. Next, the sections were incubated with a secondary antibody, which was followed by a washing process. Immunoreactivity was visualized with 3,3'-diaminobenzidine (DAB) for 5 minutes. The slides were counterstained with hematoxylin, dehydrated, and mounted with a mounting medium (Bio Mouth HM, Bio-Optica, Milano, Italy). The specimens of a human kidney and stomach were used as the positive controls of Cat-L and Cys-A, respectively. A protein block with no primary antibody was used as the negative control.

2.3. Data Collection and Interpretation

Eight areas from each slide were selected and captured with 400× magnification using a light microscope (Olympus, Tokyo, Japan) (four areas from epithelium and four areas from connective tissue were randomly selected). The cell staining pattern of Cat-L and Cys-A expression was recorded. The ImageJ program was used for counting the number of cells manually. A total of at least 1,000 cells was counted on each slide. Among these, the number of cells that showed a brown color in the cytoplasm or nucleus of the cells was considered positive. The percentage of positive cells was graded as follows: 0 = no positive cells, 1 = <10% positive cells, 2 = 10-50% positive cells, 3 = >50-80% positive cells, and 4 = >80% positive cells. The staining intensity was scored as follows: 0 = no color staining, 1 = mild staining, 2 = moderate staining, and 3 = intense staining. The multiplication of the positive cell scores (0-4) with the staining intensity scores (0-3) yielded Immunoreactive Scores (IRS) in a range of 0-12. An IRS can be interpreted as follows: 0-1 = negative, 2-3 = mild, 4-8 = moderate, and 9-12 = strongly positive [13]. The correlation between Cat-L and Cys-A expression was also evaluated.

Table 1. Demographic and clinical data of the study population.

	OLP (n=30)	Control (n=30)	p-value
Age (years) Mean ± SD Range	54.03±16.39 22 - 84	25.73±10.79 18 - 61	<0.001
Gender Male Female	11 (36.7%) 19 (63.3%)	12 (40%) 18 (60%)	0.791
Type of OLP Atrophic Erosive Reticular Plaque	20 (66.7%) 7 (23.3%) 2 (6.7%) 1 (3.3%)	n/a n/a n/a n/a	n/a
Site of Biopsy Gingiva Buccal mucosa Palate Muccobuccal fold	6 (20%) 22 (73.33%) 1 (3.33%) 1 (3.33%)	30 (100%) 0 (0) 0 (0) 0 (0)	n/a
Duration of lesions (months) Mean ± SD Range	18.84±20.94 0 - 72	n/a n/a	n/a

Note: OLP: oral lichen planus, n/a: not available.

The evaluation of cells with positive staining and cell staining intensity was performed by one investigator (N.P.). The interpretation of IHC was calibrated by an oral pathologist (W.H.). Regarding inter-investigator calibration, Cohen’s weighted kappa value was 0.834.

2.4. Statistical Analysis

The data were analyzed using SPSS version 26.0 (SPSS Inc., Illinois, USA). Mean percentages of positive cells were analyzed by Student’s t-test. The differences between groups were verified using the Mann-Whitney U test. A p-value < 0.05 was considered to be of statistical significance. Correlation analysis was performed by using Spearman’s rank.

3. RESULTS

Demographic data of the OLP and control groups are presented in Table 1. The ratio of women to men was 3:2 in both groups. The mean ages of the OLP and control groups were 54.03±16.39 and 25.73±10.79 years, respectively. The difference in age between the OLP and control groups was noted (p < 0.001). The samples of the OLP group were derived from buccal mucosa (73.33%), gingiva (20%), palate (3.33%), and mucobuccal fold (3.33%). All the control samples were obtained from gingiva. The most common clinical type of OLP in this study was the atrophic type (66.7%).

3.1. The Cell Staining Pattern of Cat-L and Cys-A

Cat-L and Cys-A were expressed in all 30 OLP specimens. In the control group, there was an expression of Cat-L and Cys-A in 25 (83.33%) and 29 (96.67%) specimens, respectively. Cat-L in OLP and normal tissues was expressed in the cytoplasm of epithelial cells. Cat-L was found mainly in the lower stratum spinosum and stratum basale (Fig. 1). However, Cys-A immunostaining in OLP and normal tissues was expressed in both the cytoplasm and nucleus of epithelial cells, and it was

exhibited in the whole epithelium (Fig. 2). The staining intensity of Cys-A was mild in the stratum basale and strong in the upper layers of epithelium and intercellular space. In connective tissue of OLP, the expressions of Cat-L and Cys-A were mostly found in inflammatory cells. For the control group, the staining pattern of Cat-L and Cys-A was similar to that of the OLP group, but the staining intensity was weaker than that in the OLP group (Figs. 1, 2).

3.2. The Percentage and Score of Positive Cells, Staining Intensity, and IRS

The mean percentages of Cat-L and Cys-A positive cells were significantly higher in the OLP group than in the control group (p < 0.001 and p = 0.037, respectively). The scores of positive cells in the OLP group ranged from 1 to 3 for Cat-L and 1 to 4 for Cys-A, while the scores of positive cells in the control group ranged from 0 to 2 for Cat-L and 0 to 3 for Cys-A, respectively. In the OLP group, 57% of samples displayed moderate staining intensity for Cat-L, and 73% displayed intense staining intensity for Cys-A. Contrarily, most of the control group displayed mild staining intensity for Cat-L and moderate staining intensity for Cys-A. The scores of positive cells and staining intensity for both Cat-L and Cys-A were significantly higher in the OLP group than in the control group (p < 0.001). Additionally, the majority of the OLP group had moderate IRS for Cat-L and Cys-A, whereas most of the control group had negative IRS for Cat-L and moderate IRS for Cys-A (p < 0.001) (Table 2).

3.3. Correlation between Cat-L and Cys-A Expression

Because the cells with positive staining were mainly found in the epithelial layer, we analyzed the correlation between the two enzymes in epithelium, connective tissue, and the whole tissue. In the control group, a strong positive correlation between Cat-L and Cys-A regarding

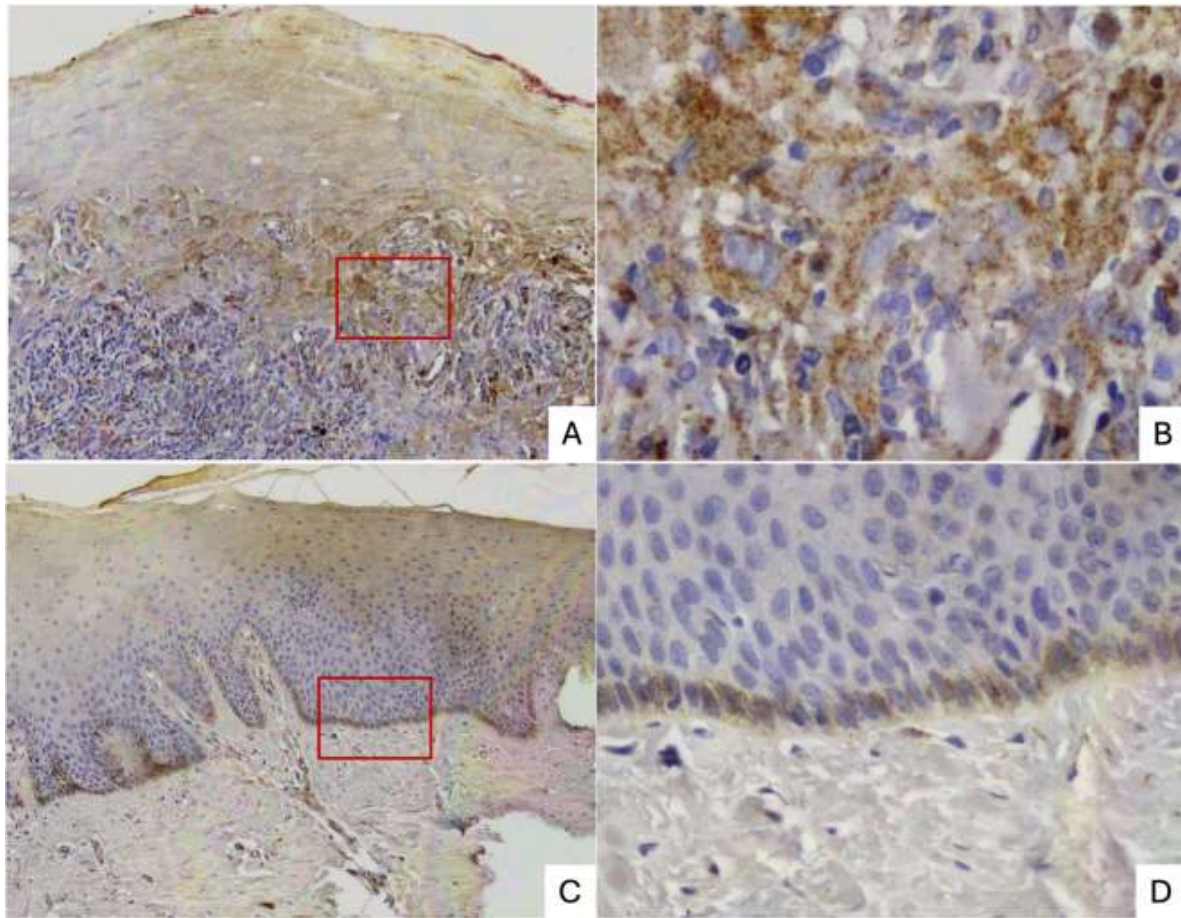

Fig. (1). The staining pattern of cathepsin L (Cat-L).
(A) $\times 100$ In OLP, Cat-L was mainly stained at the lower stratum spinosum and stratum basale of epithelium, as well as in the inflammatory cells of the connective tissue layer.
(B) $\times 400$ In OLP, Cat-L was expressed in the cytoplasm of epithelial cells and the nucleus of inflammatory cells.
(C) $\times 100$, **(D)** $\times 400$ In normal tissue, Cat-L was expressed as mild intensity and observed at stratum basale and stratum spinosum of epithelium.
 (OLP: oral lichen planus).



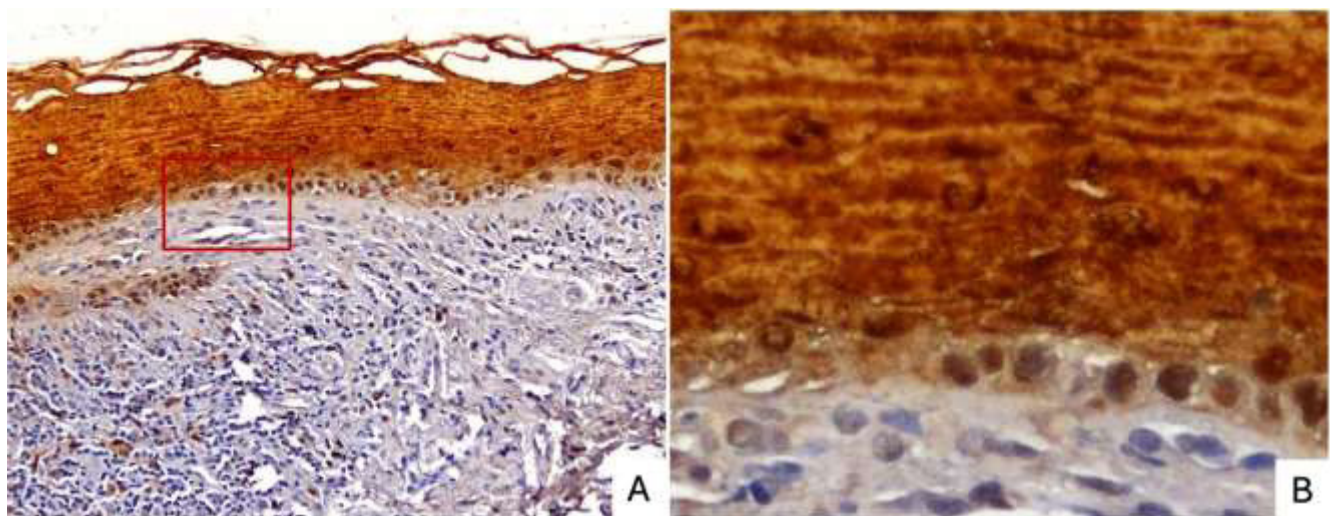

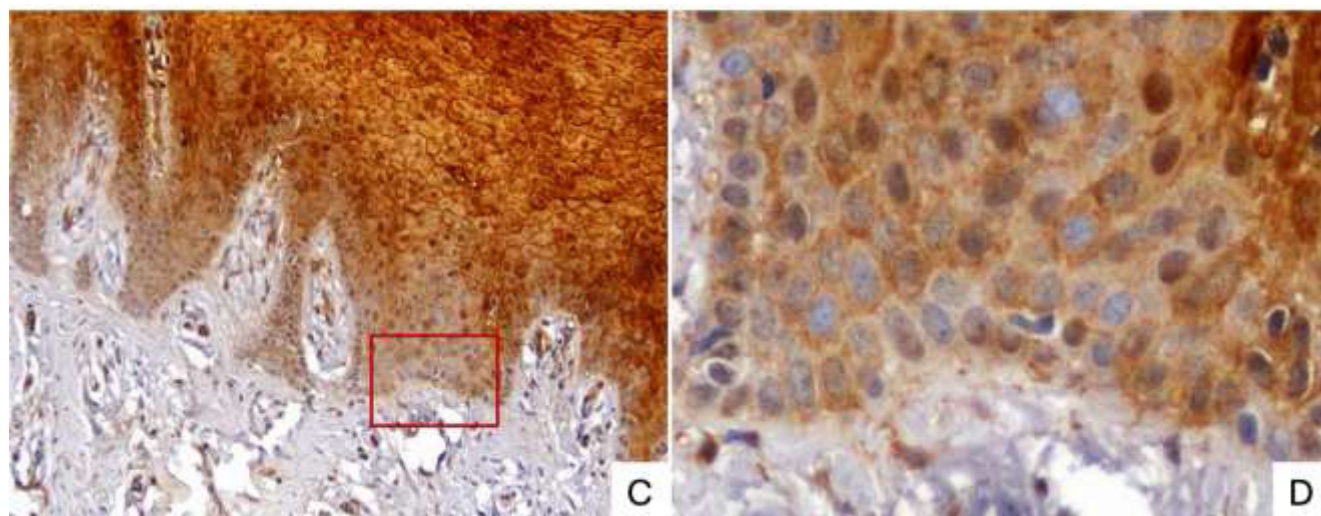

Fig. (2). The staining pattern of cystatin A (Cys-A).

(A) $\times 100$ Cys-A in OLP showed positive staining in the whole epithelium, with lower staining intensity at the stratum basale and high expression at the intercellular space. Cys-A expression was also found in the connective tissue, mostly in inflammatory cells.

(B) $\times 400$ Cys-A in OLP was expressed in the whole epithelium with lower staining intensity at the stratum basale.

(C) $\times 100$, (D) $\times 400$ Cys-A in normal tissue showed positive staining in the whole epithelium, with lower staining intensity at stratum basale and high expression at intercellular space.

(OLP: oral lichen planus).

the percentage of positive cells was found in the epithelium ($r=0.658$, $p<0.05$), but a moderate positive correlation was found in the whole tissue ($r=0.410$, $p<0.05$). There was also a moderate positive correlation found between Cat-L and Cys-A with regard to the score of positive cells and the IRS in epithelium ($r=0.563$, $p<0.01$ and $r=0.439$, $p<0.05$, respectively). However, there was no correlation observed between Cat-L and Cys-A expression in the OLP group (Table 3).

4. DISCUSSION

Our group had previously investigated the expression of Cat-L and Cys-A in OLP in a separate study. Because Cys-A has been shown to selectively inhibit Cat-L activity and to have the potential for use in cancer treatment [8], we aimed to evaluate the correlation between the

expression of Cat-L and Cys-A in OLP lesions. We found Cat-L and Cys-A in all OLP specimens. While Cat-L and Cys-A were found in 25 (83.33%) and 29 (96.67%) of the control specimens, respectively, Cat-L and Cys-A expressions were higher in the OLP group in terms of the number of positive cells, staining intensity, and IRS, than those in the control group. These results have been found to be consistent with our previous findings [7, 9], which have reported the overexpression of Cat-L and Cys-A in OLP and further confirmed the involvement of these two enzymes in OLP. Additionally, correlation analysis revealed a positive relationship between Cat-L and Cys-A in normal tissues, but no correlation was found in OLP tissues. The findings have suggested that the alterations in the levels of Cat-L and its inhibitor, Cys-A, in OLP, might be involved in the pathogenesis of the disease.

Table 2. The expression of cathepsin L and cystatin A in oral lichen planus and control groups.

	Cat-L		p-value	Csy-A		p-value
	OLP	Control	-	OLP	Control	-
No. of positive cases	30	25	-	30	29	-
No. of negative cases	0	5	-	0	1	-
Percentage of positive cells: Mean \pm SD	28.35 \pm 16.88	9.45 \pm 15.29	< 0.001	38.02 \pm 20.71	27.14 \pm 18.70	0.037
Score of positive cells: n (%)						
0 = no positive cell	0 (0)	5 (16.7)		0 (0)	1 (3.3)	
1 = < 10%	6 (20)	17 (56.7)		3 (10)	6 (20)	
2 = 10-50%	21 (70)	8 (26.7)	< 0.001	18 (60)	20 (66.7)	< 0.001
3 = > 50-80%	3 (10)	0 (0)		7 (23.3)	3 (10)	
4 = > 80%	0 (0)	0 (0)		2 (6.7)	0 (0)	

(Table 4) contd....

	Cat-L		p-value	Cys-A		p-value
	OLP	Control	-	OLP	Control	-
Staining intensity: n (%) 0 = no color 1 = mild 2 = moderate 3 = intense	0 (0) 13 (43.33) 17 (56.7) 0 (0)	5 (16.7) 22 (73.3) 3 (10) 0 (0)	< 0.001	0 (0) 4 (13.3) 4 (13.3) 22 (73.3)	1 (3.3) 10 (33.3) 12 (40) 7 (23.3)	< 0.001
IRS: n (%) 0-1 = negative 2-3 = mild 4-8 = moderate 9-12 = strongly positive	6 (20) 7 (23.3) 17 (56.7) 0 (0)	22 (73.3) 5 (16.7) 3 (10) 0 (0)	< 0.001	3 (10) 1 (3.3) 18 (60) 8 (26.7)	5 (16.7) 8 (26.7) 15 (50) 2 (6.7)	< 0.001

Note: Cat-L: cathepsin L, Cys-A: cystatin A, OLP: oral lichen planus, IRS: immunoreactive score.

Table 3. Correlation between the expression of cathepsin L and cystatin A.

		Correlation (r) between Cat-L and Cys-A			
		Percentage of Positive Cells	Score of Positive Cells	Staining Intensity	IRS
OLP	ALL	0.232	0.262	- 0.130	0.124
	EPI	0.084	0.095	- 0.130	0.003
	CNT	0.322	0.145	- 0.268	- 0.430
Control	ALL	0.410 ^a	0.237	0.334	0.292
	EPI	0.658 ^a	0.563 ^b	0.352	0.439 ^a
	CNT	0.166	0.220	0.301	0.276

Note: Cat-L: cathepsin L, Cys-A: cystatin A, OLP: oral lichen planus, IRS: immunoreactive score, ALL = epithelium + connective tissue, EPI = epithelium, CNT = connective tissue.

^aCorrelation is significant at the 0.05, ^bCorrelation is significant at the 0.01

In this study, the pattern of Cat-L expression was markedly detected in the cytoplasm of basal cells of OLP. The cytoplasmic staining of Cat-L could possibly be explained by the production of Cat-L from the endoplasmic reticulum adjacent to the nucleus, which is then released as lysosomes and dispersed throughout the cytoplasm [14]. This pattern of expression also corresponded to the histopathological characteristics of OLP, including basal cell degeneration. In the normal control specimens, Cat-L was expressed in a similar pattern to that in OLP, but its levels were lower in terms of percentage of positive cells, score of positive cells, and staining intensity. This may represent the function of Cat-L in normal conditions, such as regulating epithelial layer balance, proteolytic activity, and enhancing immune response, in which various cell activities may be more prevalent in the stratum basale [14].

Elevated Cat-L in inflammatory diseases seems to be a consequence of the pathophysiological functions of this protein. Cat-L has been found to play an important role in MHC class II in terms of the proteolytic process of endocytosed antigens and cleavage of invariant chains in MHC class II molecules [14]. The IL-8 precursor was turned into the IL-8 active form by Cat-L modulation [15]. The immunohistochemical analysis revealed significantly higher expression of IL-8 in OLP compared to the normal control [16]. In apoptosis activity, Cat-L is involved in perforin processing through cleavage of the protein at the C-terminus [17]. Cat-L is also involved in the formation of CD4+ lymphocytes and helps CD8+ lymphocytes to function optimally. Moreover, Cat-L has been found to

regulate the innate immune response through association with toll-like receptor 9 function [18]. All Cat-L functions stated above are possibly involved in OLP pathogenesis. Thus, the upregulation of Cat-L may indicate a crucial role of Cat-L in the pathogenesis of this disease.

In our current study, the expression pattern of Cys-A in OLP and normal tissues was discovered in the whole epithelial layers; it was more intense in the nucleus and intercellular space, but control specimens expressed significantly less expression. These patterns of Cys-A expression in our study have been found to be consistent with those from the study of Gupta *et al.*, which reported the activities of Cys-A at desmosomes between keratinocytes [19]. Furthermore, under normal conditions, Cys-A protects the epithelium of the skin from not only endogenous protease, but also exogenous protease from microorganisms and parasites [20]. Cys-A is mainly expressed in the differentiating and cornified layers of the epidermis of humans [11]. These pieces of evidence additionally support our study, which detected Cys-A expression in the upper epithelium of OLP and normal tissues.

Cathepsins can be regulated by their inhibitors, including cystatins [21]. According to the current research, both expressions of Cat-L and Cys-A in OLP were higher than in the controls. A positive correlation between Cat-L and Cys-A expression in normal tissues was found in this study, which may explain the function of the protease and its inhibitors in normal mucosa. However, the absence of correlation between the two enzymes in OLP may

suggest abnormal functions of the proteins, which could lead to the pathological condition of OLP. Nonetheless, to validate the intracellular action of Cat-L and Cys-A, double immunofluorescence labelling would be an appropriate technique to investigate the distribution of these two proteins in the same sample of cells.

In addition to Cat-L and Cys-A, other cysteine proteases and inhibitors are involved in the pathogenesis of OLP [7, 9, 22, 23]. Previous studies have reported significantly increased expression of cathepsin K [22] and cathepsin B [24] in OLP compared to normal tissues analyzed by using the IHC method. Talungchit *et al.* reported that cystatin SA may be used as a salivary biomarker in OLP [23]. The activity of a cysteine protease is regulated by a number of inhibitors, including the three cysteine groups, tyrosins, serpins, and others [5]. Besides, a report showed redundancy among cysteine cathepsins in murine experimental autoimmune encephalomyelitis [25], implying that many proteases and their inhibitors could be involved in OLP pathogenesis. Thus, a quantitative study should be performed in the future to determine which type of cathepsin plays the most important role in OLP.

There are some limitations to this study. The mean age of the OLP group was significantly different from the control group because the control specimens were derived from 18-30 years old patients who had undergone third molar removal surgery. Thus, the comparison of tissue characteristics or cellular processes with aging factors may be limited. Moreover, most OLP specimens were derived from buccal mucosa, which is a non-keratinized tissue. On the other hand, all specimens from the control group were derived from gingiva, which is a keratinized tissue. Although we mainly investigated the epithelium layer in both types of tissues, the different types of tissue in this study may affect the interpretation of the results. Thus, a future study that controls these factors is required for better clarification of Cat-L and Cys-A functions in OLP.

CONCLUSION

The principal findings of this study are that Cat-L and Cys-A play a role in OLP. The pathophysiology of OLP may be related to changes in the expression of the cysteine protease, Cat-L, and its inhibitor, Cys-A. This has been the first study to investigate the correlation between Cat-L and Cys-A in OLP. However, further study is required to conclusively determine the relationship between these two proteins in OLP.

LIST OF ABBREVIATIONS

Cat-L	=	Cathepsin L
Cys-A	=	Cystatin A
DAB	=	3,3'-diaminobenzidine
IHC	=	Immunohistochemistry
IL-8	=	Interleukin-8
IRS	=	Immunoreactive Score

MHC	=	Major Histocompatibility Complex
OLP	=	Oral Lichen Planus
SCC	=	Squamous Cell Carcinoma

AUTHORS' CONTRIBUTION

It is hereby acknowledged that all authors have accepted responsibility for the manuscript's content and consented to its submission. They have meticulously reviewed all results and unanimously approved the final version of the manuscript.

ETHICS APPROVAL AND CONSENT TO PARTICIPATE

This research was approved by the ethics committee for human research at Srinakharinwirot University with certification number SWUEC-029/2563X.

HUMAN AND ANIMAL RIGHTS

All human research procedures were followed in accordance with the ethical standards of the committee responsible for human experimentation (institutional and national), and with the Helsinki Declaration of 1975, as revised in 2013.

CONSENT FOR PUBLICATION

Tissue specimens were collected during the third molar removal surgery from volunteers who had given their written informed consent.

STANDARDS OF REPORTING

STROBE guidelines were followed.

AVAILABILITY OF DATA AND MATERIALS

The data supporting the findings of the article are available upon reasonable request from the corresponding author [P.T].

FUNDING

This study was supported by a grant from the Faculty of Dentistry, Srinakharinwirot University (grant no.361/2562).

CONFLICT OF INTEREST

The authors declare no conflict of interest related to this study.

ACKNOWLEDGEMENTS

Declared none.

REFERENCES

- [1] Aghbari SMH, Abushouk AI, Attia A, *et al.* Malignant transformation of oral lichen planus and oral lichenoid lesions: A meta-analysis of 20095 patient data. *Oral Oncol* 2017; 68: 92-102. <http://dx.doi.org/10.1016/j.oraloncology.2017.03.012> PMID: 28438300
- [2] Mutafchieva MZ, Draganova-Filipova MN, Zagorchev PI, Tomov GT. Oral Lichen Planus - Known and unknown: A review. *Folia Med* 2018; 60(4): 528-35. <http://dx.doi.org/10.2478/folmed-2018-0017> PMID: 31188760
- [3] Sugarman PB, Savage NW, Walsh LJ, *et al.* The pathogenesis of

- oral lichen planus. *Crit Rev Oral Biol Med* 2002; 13(4): 350-65.
<http://dx.doi.org/10.1177/154411130201300405> PMID: 12191961
- [4] El-Ashmawy AA, Abd El-Naby NM, Ghoraba HM, El Ashmawy ZA. Immunohistochemical expression of cathepsin L in atopic dermatitis and lichen planus. *Indian J Dermatol* 2015; 60(1): 13-20.
<http://dx.doi.org/10.4103/0019-5154.147779> PMID: 25657391
- [5] Turk V, Stoka V, Vasiljeva O, et al. Cysteine cathepsins: From structure, function and regulation to new frontiers. *Biochim Biophys Acta Proteomics* 2012; 1824(1): 68-88.
<http://dx.doi.org/10.1016/j.bbapap.2011.10.002> PMID: 22024571
- [6] Bylaite M, Moussali H, Marciukaitiene I, Ruzicka T, Walz M. Expression of cathepsin L and its inhibitor hurpin in inflammatory and neoplastic skin diseases. *Exp Dermatol* 2006; 15(2): 110-8.
<http://dx.doi.org/10.1111/j.1600-0625.2005.00389.x> PMID: 16433682
- [7] Kitkhajornkiat A, Rungsriyanont S, Talungchit S, Jirawechwongsakul P, Taebunpakul P. The expression of Cathepsin L in oral lichen planus. *J Oral Biol Craniofac Res* 2020; 10(3): 281-6.
<http://dx.doi.org/10.1016/j.jobcr.2020.06.003> PMID: 32612918
- [8] Bratovš A, Kramer L, Mikhaylov G, Vasiljeva O, Turk B. Stefin A-functionalized liposomes as a system for cathepsins S and L-targeted drug delivery. *Biochimie* 2019; 166: 94-102.
<http://dx.doi.org/10.1016/j.biochi.2019.05.018> PMID: 31163196
- [9] Bangsuwan P, Hirunwidchayarat W, Jirawechwongsakul P, Talungchit S, Taebunpakul P. Expression of cathepsin B and cystatin A in oral lichen planus. *J Int Soc Prev Community Dent* 2021; 11(5): 566-73.
http://dx.doi.org/10.4103/jispcd.JISPCD_97_21 PMID: 34760802
- [10] Aničin A, Gale N, Šmid L, Kos J, Strojjan P. Expression of stefin A is of prognostic significance in squamous cell carcinoma of the head and neck. *Eur Arch Otorhinolaryngol* 2013; 270(12): 3143-51.
<http://dx.doi.org/10.1007/s00405-013-2465-5> PMID: 23545885
- [11] Palungwachira P, Kakuta M, Yamazaki M, et al. Immunohistochemical localization of cathepsin L and cystatin A in normal skin and skin tumors. *J Dermatol* 2002; 29(9): 573-9.
<http://dx.doi.org/10.1111/j.1346-8138.2002.tb00182.x> PMID: 12392065
- [12] Faul F, Erdfelder E, Buchner A, Lang AG. Statistical power analyses using G*Power 3.1: Tests for correlation and regression analyses. *Behav Res Methods* 2009; 41(4): 1149-60.
<http://dx.doi.org/10.3758/BRM.41.4.1149> PMID: 19897823
- [13] Remmele W, Stegner HE. [Recommendation for uniform definition of an immunoreactive score (IRS) for immunohistochemical estrogen receptor detection (ER-ICA) in breast cancer tissue]. *Pathologe* 1987; 8(3): 138-40.
 PMID: 3303008
- [14] Conus S, Simon H. Cathepsins and their involvement in immune responses. *Swiss Med Wkly* 2010; 140: w13042.
<http://dx.doi.org/10.4414/smw.2010.13042> PMID: 20648403
- [15] Ohashi K, Naruto M, Nakaki T, Sano E. Identification of interleukin-8 converting enzyme as cathepsin L. *Biochim Biophys Acta Proteomics* 2003; 1649(1): 30-9.
[http://dx.doi.org/10.1016/S1570-9639\(03\)00152-3](http://dx.doi.org/10.1016/S1570-9639(03)00152-3) PMID: 12818188
- [16] Babiuch K, Kuśnierz-Cabala B, Kęsek B, Okoń K, Darczuk D, Chomyszyn-Gajewska M. Evaluation of proinflammatory, NF-kappaB dependent cytokines: IL-1 α , IL-6, IL-8, and TNF- α in tissue specimens and saliva of patients with oral squamous cell carcinoma and oral potentially malignant disorders. *J Clin Med* 2020; 9(3): 867.
<http://dx.doi.org/10.3390/jcm9030867> PMID: 32245251
- [17] Konjar Š, Sutton VR, Hoves S, et al. Human and mouse perforin are processed in part through cleavage by the lysosomal cysteine proteinase cathepsin L. *Immunology* 2010; 131(2): 257-67.
<http://dx.doi.org/10.1111/j.1365-2567.2010.03299.x> PMID: 20497254
- [18] Matsumoto F, Saitoh S, Fukui R, et al. Cathepsins are required for Toll-like receptor 9 responses. *Biochem Biophys Res Commun* 2008; 367(3): 693-9.
<http://dx.doi.org/10.1016/j.bbrc.2007.12.130> PMID: 18166152
- [19] Gupta A, Nitoiu D, Brennan-Crispi D, et al. Cell cycle- and cancer-associated gene networks activated by Dsg2: Evidence of cystatin A deregulation and a potential role in cell-cell adhesion. *PLoS One* 2015; 10(3): e0120091.
<http://dx.doi.org/10.1371/journal.pone.0120091> PMID: 25785582
- [20] Zavasnik-Bergant T. Cystatin protease inhibitors and immune functions. *Front Biosci* 2008; Volume(13): 4625-37.
<http://dx.doi.org/10.2741/3028> PMID: 18508534
- [21] Soond SM, Kozhevnikova MV, Townsend PA, Zamyatnin AA Jr. Cysteine Cathepsin Protease Inhibition: An update on its Diagnostic, Prognostic and Therapeutic Potential in Cancer. *Pharmaceuticals* 2019; 12(2): 87.
<http://dx.doi.org/10.3390/ph12020087> PMID: 31212661
- [22] Siponen M, Bitu CC, Al-Samadi A, Nieminen P, Salo T. Cathepsin K expression is increased in oral lichen planus. *J Oral Pathol Med* 2016; 45(10): 758-65.
<http://dx.doi.org/10.1111/jop.12446> PMID: 27152719
- [23] Talungchit S, Buajeeb W, Lerdtripop C, et al. Putative salivary protein biomarkers for the diagnosis of oral lichen planus: A case-control study. *BMC Oral Health* 2018; 18(1): 42.
<http://dx.doi.org/10.1186/s12903-018-0504-8> PMID: 29534707
- [24] Satelur KP, Bopaiah S, Bavle RM, Ramachandra P. Role of Cathepsin B as a Marker of Malignant Transformation in Oral Lichen Planus: An Immunohistochemical Study. *J Clin Diagn Res* 2017; 11(8): ZC29-32.
<http://dx.doi.org/10.7860/JCDR/2017/30740.10274> PMID: 28969269
- [25] Allan ERO, Yates RM. Redundancy between cysteine cathepsins in murine experimental autoimmune encephalomyelitis. *PLoS One* 2015; 10(6): e0128945.
<http://dx.doi.org/10.1371/journal.pone.0128945> PMID: 26075905