

# Assessment of Sticky Bone in One- Stage Lateral Sinus Lift Procedures: A 4 year Retrospective Study



Ziad Albash<sup>1,\*</sup> and Ali Khalil<sup>2</sup>

<sup>1</sup>Oral & Maxillofacial Surgery, Faculty of Dentistry, Tishreen University, Syria

<sup>2</sup>Oral & Maxillofacial Surgery, Faculty of Dentistry, Manara University, Syria

© 2024 The Author(s). Published by Bentham Open.

This is an open access article distributed under the terms of the Creative Commons Attribution 4.0 International Public License (CC-BY 4.0), a copy of which is available at: <https://creativecommons.org/licenses/by/4.0/legalcode>. This license permits unrestricted use, distribution, and reproduction in any medium, provided the original author and source are credited.



\*Address correspondence to this author at the Oral & Maxillofacial Surgery, Faculty of Dentistry, Tishreen University, Syria; E-mail: [Zeyadalbash@yahoo.com](mailto:Zeyadalbash@yahoo.com)

Published: June 06, 2024

Cite as: Albash Z, Khalil A. Assessment of Sticky Bone in One- Stage Lateral Sinus Lift Procedures: A 4 year Retrospective Study. Open Dent J, 2024; 18: e18742106308888. <http://dx.doi.org/10.2174/0118742106308888240531110255>



Send Orders for Reprints to [reprints@benthamscience.net](mailto:reprints@benthamscience.net)

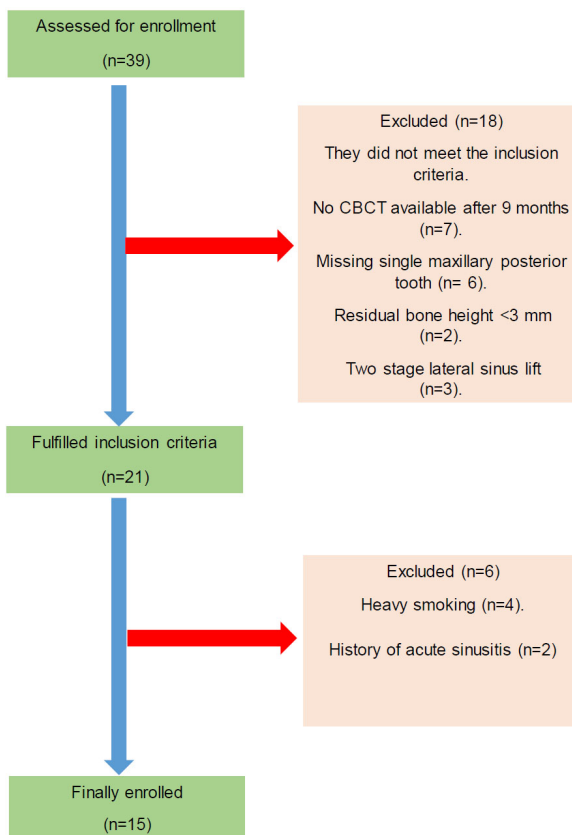

Fig. (1). Flowchart.

**DISCLAIMER:** The above article has been published, as is, ahead-of-print, to provide early visibility but is not the final version. Major publication processes like copyediting, proofing, typesetting and further review are still to be done and may lead to changes in the final published version, if it is eventually published. All legal disclaimers that apply to the final published article also apply to this ahead-of-print version.