1874-2106/22



OPINION ARTICLE

Analysis of Expression of Myofibroblasts in Oral Submucous Fibrosis: An Immunohistochemistry Study

Nidhi Puri^{1,*}, Upasana S. Ahuja¹, Ritu Gupta², Piyush Gandhi³, Ramandeep S. Punia⁴ and Akshi Choudhary¹

¹Department of Oral Medicine and Radiology, I.T.S Centre for Dental Studies and Research, Murad Nagar Ghaziabad, UP, India ²Department of Public Health Dentistry, I.T.S Centre for Dental Studies and Research, Murad Nagar Ghaziabad, UP, India ³Department of Oral Pathology and Microbiology, Dasmesh Institute of Research and Dental Sciences, Faridkot, India ⁴Department of Oral Medicine and Radiology, Dasmesh Institute of Research and Dental Sciences, Faridkot, India

Abstract:

Background:

Oral submucous fibrosis (OSMF) is a chronic disease that produces tissue fibrosis and is considered to be a potentially malignant disorder. The exact pathogenesis and malignant conversion mechanism of this disorder are still unknown. Myofibroblasts have been implicated as one of the possible pathological mechanisms responsible for the pathophysiology of OSMF. The present study was conducted to evaluate the expression of myofibroblasts (MF) in normal mucosa and different grades of OSMF.

Materials & Methods:

The sample consisted of a total of 80 specimens. The study group included specimens from clinically and histopathologically confirmed OSMF patients. The specimens were divided into four groups. Group 1 consisted of 19 specimens of grade III OSMF. Group II had 20 specimens of grade II OSMF, Group 3 with 21 specimens of grade I OSMF, and Group 4 constituted a control group of 20 normal epithelium specimens. Two sections each from all the four groups were obtained. While one section was stained with H and E, the other section was stained immunohistochemically using α -smooth muscle antibody. For analysis, the expression of myofibroblasts was categorized as strong, moderate, weak, or absent. All the results were recorded and subjected to statistical analysis.

Results:

In OSMF patients, irrespective of the grade, the expression of myofibroblast was strong in 28.33 percent of the patients, while it was moderate and weak in 30.00 percent and 40.00 percent of the patients, respectively. Expression of myofibroblast was noted to be significantly increased in grade III OSMF patients as compared to controls as well as grade I OSMF patients (p-value < 0.05).

Conclusion:

Myofibroblasts expression is significantly raised in OSMF patients. The expression can also be correlated within different grades of OSMF where advanced stages show comparatively high expression of these smooth muscles like fibroblasts. Hence, we suggest that myofibroblasts could be assessed as markers for analyzing the progression of OSMF.

keywords: Oral submucous fibrosis, Potentially malignant disorders, Myofibroblast, Immunohistochemistry, Smooth muscle cells, Chronic disease.

| Article History | Received: August 19, 2021 | Revised: September 15, 2021 | Accepted: November 18, 2021 |
|-----------------|---------------------------|-----------------------------|-----------------------------|
| | | | |

1. INTRODUCTION

Oral submucous fibrosis (OSMF) is a chronic progressive disease that produces scars and tissue fibrosis; it is considered to be potentially malignant. Epidemiological studies have revealed that cases of OSMF occur globally. In India, most of the cases are concentrated in South India, and the incidence and prevalence of OSMF have increased manifolds from an estimated 250,000 cases in 1980 to 14 million cases in 2010 [1]. Pathological characteristics include chronic inflammation in lamina propria or deep connective tissues with collagen deposition below the oral mucosal epithelium along with degenerative changes in the

^{*} Address correspondence to this author at the Department of Oral Medicine and Radiology, I.T.S Centre for Dental Studies and Research, Murad Nagar Ghaziabad, UP, India; Tel: 8054946185; E-mail: drnidhipuri16@gmail.com

muscles [2]. Various hypotheses proposed in the past suggest a multifactorial origin for this condition ranging from areca nuts, spices, tobacco, as well as genetic propensity [3].

The exact pathophysiological and molecular mechanism of development of OSMF and its advancement to malignancy is still unclear. The emerging pattern suggested is the injury leading to inflammatory response and release of mediators that cause epithelial-mesenchymal transition (EMT), causing fibrosis. The roles of extracellular matrix (ECM) formation and EMT in OSMF are supported by the fact that many mediators such as cytokines and proteins and many signaling pathways involved had been activated in disorders like OSMF, which alter the normal healing process [4].

The most common signs and symptoms include dry mouth, blanched leathery mucosa, burning sensation, pain, restricted tongue mobility, depapillation, trismus, and dysphagia [5]. OSMF contributes significantly to mortality because of its high malignant transformation rate that may range from 1.5-15% [6].

The myofibroblasts can be stated as simply smooth muscle-like fibroblasts. They are addressed as either activated smooth muscle cells or lipocytes as they have a propensity to store retinoids and can be addressed as stellate cells that change shape during transient differentiation [7]. Whenever a cell is injured, the fibroblasts are recruited locally, possibly originating myofibroblasts. The vascular smooth muscle cells around the vessels and epithelial-mesenchymal transition could be another possible source of origin of myofibroblasts [8].

Myofibroblasts have been implicated as one of the possible pathological mechanisms responsible for OSMF and its conversion to malignancy; thus, they need to be studied extensively in these disorders. The present study was conducted to evaluate the expression of myofibroblasts in different grades of OSMF, considering the hypothesis that myofibroblasts play a role in the advancement of OSMF and may be one of the factors responsible for malignant transformation.

2. MATERIALS AND METHODS

The present cross-sectional *in vitro* study was conducted to evaluate the expression of myofibroblasts in OSMF patients. The patients reported to the OPD of a reputed dental college in the north who were clinically and histopathologically diagnosed with OSMF were included in the study. OSMF was categorized according to the grading given by Passi D *et al.* in 2017 [9]. The ethical committee clearance was taken from the institutional ethical committee with the ethical number ITS/02/2056/2020. All the subjects were briefed about the study, and written informed consent was obtained.

For this immunohistochemical study, all the samples obtained were freshly stained, and formalin-fixed and paraffinembedded tissue blocks were constructed. The specimens obtained from the study patients were divided into four groups. Group 1 consisted of 19 specimens of grade III OSMF, Group II with 20 specimens of grade II OSMF and Group 3 with 21 specimens of grade I OSMF. Group 4 constituted a control group of 20 normal epithelium specimens taken from the patients who were undergoing minor oral surgical procedures such as frenectomies, extractions, and flap surgeries in the dental hospital.

Two sections each from both the OSMF patients and the control group were obtained. One section was stained with H and E, and findings were recorded, while the other section was stained immunohistochemically using α -SMA antibody by indirect peroxidase-antiperoxidase. The kit used was provided by Leica Biosystems, New Delhi. The standard procedure of IHC was used for performing analysis. In order to evaluate the specificity of the immunoreactions, both known positive and negative tissue controls were considered. The fibroblasts in the control group simulated the positive control, and the omission of antibodies was taken as the negative control.

The handling of tissue for IHC is technique sensitive; therefore, for the adhesion of the tissues for the IHC procedure, the slides were coated with the poly-L-lysine solution. Fixation of the tissues was done in 10% formalin, and thin 3-5-micron sections were taken to assess the results.

Stromal spindle cells positive for α -SMA were considered as myofibroblasts. The immunostaining for α -SMA was carried out, involving the demonstration of antigens in tissues and cells by the binding of an antibody to the antigen of interest. This step was followed by the detection of the bound antibody by an enzyme chromogenic system.

Two experienced oral pathologists with an average of 5 years of experience interpreted the samples in all four groups. All the sections were counted twice to avoid intra-observer variability. The samples with a hundred percent inter-observer agreement were included in the study and analyzed statistically to remove any bias from inter-observer variability. Both the oral pathologists were completely blinded about the samples while reporting.

The evaluation was done by assessing the three parameters: percentage of staining positive cells for alpha-SMA, staining intensity, and finally, the staining index.

Staining intensity was evaluated as follows: 0% = with no staining; 1% = staining positivity observed only at a magnification of ×400; 2% = staining was obvious at ×100 only, and 3% = where positivity was appreciable even at ×40.

For staining percentage, the percentage of cells was calculated. No positive cells were considered as 0, 1-25% of positive cells were given a score of 1, 25-50% positive cells were given a score of 3.

Calculation of the staining index was done by multiplying staining intensity and percentage of staining cells. The final expression of myofibroblasts or staining index was interpreted as strong (score above 4), moderate (score 3-4), weak (score 1-2), or absent (score 0).

All the results were recorded and analyzed by SPSS software version 23 for statistical analysis.

| Expression of Myofibroblast | | N=20 | N=21 | | Percentage Expression of Staining Index |
|-----------------------------|---|------|------|----|---|
| Strong | 9 | 5 | 3 | 0 | 28.33% |
| Moderate | 6 | 7 | 5 | 0 | 30% |
| Weak | 4 | 8 | 12 | 0 | 40% |
| Absent | 0 | 0 | 1 | 20 | 1.66% |

Table 1. Mean and standard deviation of staining intensity, staining percentage and staining index in control group and various grades of OSMF.

3. RESULTS

Table 1 represents the mean and standard deviation of staining intensity, staining percentage, and staining index in the control group and various grades of OSMF.

Table 2 represents the number of samples showing the final expression of myofibroblast or staining index in control and study groups. Expression of myofibroblast was noted to be negative in all the patients of the control group (Group 4). In the OSMF group (Grade I, Grade II, and Grade III combined),

expression of myofibroblast was strong in 28.33 percent of the patients, while it was moderate and weak in 30 and 40 percent of the patients, respectively.

In Table 3, the Fisher Halton Exact Test was applied to compare the expression of the percentage of the myofibroblasts in different groups. The p-value was found to be highly significant (p=0.000) when OSMF patients, irrespective of grades, were compared with the control group. The results revealed that myofibroblasts were significantly increased in OSMF patients.

Table 2. No of sections showing Expression of myofibroblast in control and Study groups.

| - | No. of Samples | Staining Inte | Staining Intensity | | Staining Percentage | | Staining Index | |
|----------------|----------------|---------------|--------------------|------|---------------------|------|----------------|--|
| Grade III OSMF | 19 | 2.50 | 0.78 | 1.90 | 0.83 | 4.75 | 0.40 | |
| Grade II OSMF | 20 | 1.98 | 0.80 | 0.73 | 0.98 | 1.94 | 0.80 | |
| Grade I OSMF | 21 | 1.20 | 0.70 | 0.81 | 0.46 | 0.97 | 0.50 | |
| Control group | 20 | 0.00 | 0.00 | 0.00 | 0.00 | 0.00 | 0.00 | |

| Groups | Absent N(%) | Weak N(%) | Moderate N(%) | Strong N(%) | Total N(%) | Fisher Halton Exact Test | | |
|----------------------------|----------------|--------------|------------------|----------------|---------------|--------------------------|--------------|--|
| | | | | | | p-value | Significance | |
| Grade III OSMF Group 1 | 00 (0.0) | 04(21.1) | 06(31.6) | 09(47.4) | 19(100.0) | 0.000 | Significant | |
| Grade II OSMF Group 2 | 00 (0.0) | 08(40.0) | 07(35.0) | 05(25.0) | 20(100.0) | | | |
| Grade I OSMF Group 3 | 01(4.8) | 12(57.1) | 05(23.8) | 03(14.3) | 21(100.0) | | | |
| Control | 20 (100.0) | 00(0.0) | 00(0.0) | 00(0.0) | 20(100.0) | | | |

Table 3. Comparison of percentage of myofibroblast expression in different groups.

Table 4. Comparison of percentage of myofibroblast expression in between the different grades of OSMF.

| Groups | Absent | Weak | Moderate | Strong | Total | Chi-Square/Fisher Halton Exact Test | | | |
|---------------------------|----------|----------|----------|----------|-----------|-------------------------------------|-----------------|-------|-----------------|
| | N(%) | N(%) | N(%) | N(%) | N(%) | p-value | Significance | | |
| | 01(4.8) | 12(57.1) | 05(23.8) | 03(14.3) | 21(100.0) | 0.456 | Non-Significant | | |
| OSMF Vs Grade II OSMF | 00 (0.0) | 08(40.0) | 07(35.0) | 05(25.0) | 20(100.0) | | | | |
| | 00 (0.0) | 08(40.0) | 07(35.0) | 05(25.0) | 20(100.0) | | | 0.282 | Non-Significant |
| Grade III OSMF | 00 (0.0) | 04(21.1) | 06(31.6) | 09(47.4) | 19(100.0) | | | | |
| Grade I | 01(4.8) | 12(57.1) | 05(23.8) | 03(14.3) | 21(100.0) | 0.046 | Significant | | |
| OSMF Vs Grade III OSMF | 00 (0.0) | 04(21.1) | 06(31.6) | 09(47.4) | 19(100.0) | | | | 1 |

4 The Open Dentistry Journal, 2022, Volume 16

Table 4 depicts the comparison within different grades of OSMF. No significant difference in the myofibroblasts was seen in the comparison of grade 1 and grade 2 OSMF and also while comparing grade III and grade II OSFM. The results were statistically significant when comparing grade I and grade III subjects, with a p-value of 0.005. Thus, the maximum expression of myofibroblasts was found in grade III OSMF patients.

Fig. (1) shows normal epithelium, Fig. (2) shows myofibroblasts expression in grade II OSMF, and Fig. (3) represents the expression of myofibroblasts in grade III OSMF.

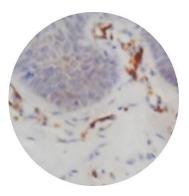

Fig. (1). Normal epithelium with no expression of myofibroblasts.

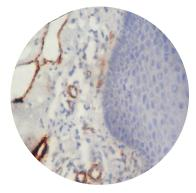

Fig. (2). Grade II OSMF showing expression of myofibroblasts on IHC.

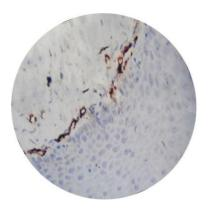

Fig. (3). Grade III OSMF showing expression of myofibroblasts on IHC.

4. DISCUSSION

Oral submucous fibrosis (OSMF) is a premalignant disorder mainly associated with the chewing of areca nut (betel nut). The habit is more prevalent in South Asian populations but has been increasing in Europe and North American regions. The increase in consumption of areca nut and tobacco, along with their easy availability, has led to a sharp rise in the incidence and prevalence of OSMF.

OSMF has been considered under the classification of potentially malignant disorders by the WHO Collaborating Centre for Oral Cancer and Precancer since 2008 [10]. It has a high malignant transformation rate, but the reason behind the mechanism of malignant conversion is still controversial and unclear.

Various pathological mechanisms have been described for OSMF, but still, the exact pathogenesis remains unclear. By considering the role of myofibroblasts in the pathogenesis and malignant transformation of this morbid premalignant disorder, the present study was planned to evaluate the expression of myofibroblasts in different grades of OSMF.

Myofibroblasts have been identified in most fibrotic conditions. Myofibroblasts are unique cells resembling smooth muscle cells and fibroblasts and can be located by the expression of alpha-smooth muscle actin (α SMA). Newer studies on pathophysiology suggest the possible role of extracellular matrix (ECM) and epithelial-mesenchymal transition (EMT) in the advancement of this disorder as well as conversion to malignancy [11].

Fibrosis is usually a part of the wound-healing mechanism when in check but could be pathogenic if it remains uncontrolled, leading to scarring by remodeling of extracellular matrix (ECM) [12]. Recent evidence appreciates the belief that conversion of fibroblast to myofibroblasts is important for the cells to perform healing functions. It is believed that myofibroblasts play a primary role in the production of ECM after injury and thus can be related to the possible pathogenesis of OSMF [13].

In the present study, expression of myofibroblast was found to be negative in all the normal epithelium specimens (control group). In the OSMF patients, irrespective of the grade, the expression of myofibroblast was strong in 28.33 percent of the patients and weak in 40 percent of the patients.

Angadi *et al.* studied 70 OSMF patients, noted the increased presence of myofibroblasts in OSMF, and suggested that OSMF is an abnormal healing process in response to chronic irritation. Their potential use as markers for evaluating the severity of OSMF has also been suggested [13].

Our results were found to be consistent with the results of Philip *et al.* (2014), who also found a significant increase in the staining index of myofibroblasts in different histological grades of OSMF [1].

Gandhi P *et al.* compared the presence of myofibroblasts in normal mucosa, different grades of OSMF, and oral squamous cell carcinoma (OSCC). The results of this study were in accordance with the present study, where the presence of myofibroblasts was found to be significantly higher in OSMF

Myofibroblasts in Oral Submucous Fibrosis

cases when compared with normal epithelium specimens. The presence of myofibroblasts was also significantly higher in OSCC cases. These findings favored the possibility that OSMF could represent an abnormal healing process in response to irritational factors such as areca nut and other etiological agents [14].

The presence of myofibroblasts has been described and studied in most fibrotic conditions characterized by tissue retraction and remodeling [15]. In the present study, the expression of myofibroblast was significantly increased in OSMF patients compared to normal epithelium.

Filament systems of human cells, actin, vimentin, desmin, laminin, or glial fibrillary acidic proteins differentiate myofibroblasts from smooth muscle cells. Beta and gamma actins are expressed by all cells, including myofibroblasts that stain positively for α smooth muscle actin (SMA) [7]. In addition to α SMA expression, few newer biomarkers for myofibroblasts have been studied, such as soothelin and xylosyl transferase-I activity as proposed by various authors [16, 17].

Gupta K *et al.* compared the distribution of myofibroblasts using alpha-smooth muscle actin (α -SMA) in oral leukoplakia, OSMF, and various histopathological grades OSCC. Sixty formalin-fixed paraffin-embedded tissue blocks consisting of leukoplakia, various grades of dysplasia, OSMF, and OSCC were subjected to immunohistochemistry. On comparison of the frequency of mean scores in OL, OSMF, and OSCC, the values were 0.6 ± 0.2 (0-2), 1.2 ± 0.68 (1-2), and 2.6 ± 1.34 (0-4), respectively, which is in line with the results of the present study in the OSMF group. The authors concluded that MFs create a permissive environment for tumor invasion in OSCC and also have a role in the pathogenesis of OSMF [18].

Immunohistochemistry (IHC) is a promising adjunctive technique in the evaluation of soft tissue pathologies. Many pathologies, mainly fibrous, fibro-histiocytic, and lipomas, are still based on histology, but few still remain unclassified due to variability and complexity in the expression of many antigens. Many antibodies were considered to be effective only in frozen sections, but in IHC, newer modalities of antigen recovery and retrieval have made possible the application of many antibodies, thus accentuating the diagnosis [19].

OSMF shows a high malignant conversion rate as reported in the literature. Thus, the present study evaluated the expression of myofibroblasts in different grades of OSMF. There was no statistical difference obtained on comparing grade 1 and grade II specimens, which could be attributed to a bit smaller sample size for each grade. However, there was a highly significant increase in MF expression when grade I and grade III were compared, giving a possibility that the expression of these smooth muscle cells could be related to the severity of the disorder and may have a potential role in the malignant conversion of OSMF.

CONCLUSION

Expression of myofibroblasts is significantly raised in OSMF patients compared to healthy controls. As the grade of OSMF advances, the expression of myofibroblasts also increases. Hence, we suggest that myofibroblasts could be assessed as markers for analyzing the progression of OSMF. Future studies are required to study the exact role of myofibroblast expression in the malignant transformation of OSMF.

ETHICS APPROVAL AND CONSENT TO PARTICIPATE

The ethical committee clearance was taken from the institutional ethical committee with ethical no of ITS/02/2056/2020.

HUMAN AND ANIMAL RIGHTS

No animals were used in this research. All human research procedures were followed in accordance with the ethical standards of the committee responsible for human experimentation (institutional and national), and with the Helsinki Declaration of 1975, as revised in 2013.

CONSENT FOR PUBLICATION

Written consent was obtained from the patients.

STANDARDS OF REPORTING

STROBE guidelines and methodologies were followed in this study.

AVAILABILITY OF DATA AND MATERIALS

Not applicable.

FUNDING

None.

CONFLICT OF INTEREST

The authors declare no conflict of interest, financial or otherwise.

ACKNOWLEDGEMENTS

Declared none.

REFERENCES

- Kumar TD, Kumar AR, Philip T, Priyadharsini N, Rajkumar K, Karthik KR. Immunohistochemical evaluation of myofibroblasts using alpha-smooth muscle actin in oral submucous fibrosis. SRM J Res Dent Sci 2014; 5(4): 243-7.
 - [http://dx.doi.org/10.4103/0976-433X.145126]
- [2] Arakeri G, Brennan PA. Dietary copper: A novel predisposing factor for oral submucous fibrosis? Med Hypotheses 2013; 80(3): 241-3. [http://dx.doi.org/10.1016/j.mehy.2012.11.038] [PMID: 23265359]
- [3] Rai A, Siddiqui M, Parveen S, Parveen S, Rasheed A, Ali S. Molecular pathogenesis of oral submucous fibrosis: A critical appraisal. Biomed Pharmacol J 2019; 12(4): 2027-36. [http://dx.doi.org/10.13005/bpj/1835]
- [4] Ni WF, Tsai CH, Yang SF, Chang YC. Elevated expression of NF-κB in oral submucous fibrosis – Evidence for NF-κB induction by safrole in human buccal mucosal fibroblasts. Oral Oncol 2007; 43(6): 557-62. [http://dx.doi.org/10.1016/j.oraloncology.2006.06.007] [PMID: 16996785]
- [5] Rao NR, Villa A, More CB, Jayasinghe RD, Kerr AR, Johnson NW. Oral submucous fibrosis: a contemporary narrative review with a proposed inter-professional approach for an early diagnosis and clinical management. J Otolaryngol Head Neck Surg 2020; 49(1): 3. [http://dx.doi.org/10.1186/s40463-020-0399-7] [PMID: 31915073]

6 The Open Dentistry Journal, 2022, Volume 16

- [6] Bari S, Metgud R, Vyas Z, Tak A. An update on studies on etiological factors, disease progression, and malignant transformation in oral submucous fibrosis. J Cancer Res Ther 2017; 13(3): 399-405. [PMID: 28862199]
- [7] Powell DW. Myofibroblasts: paracrine cells important in health and disease. Trans Am Clin Climatol Assoc 2000; 111: 271-92.
 [PMID: 10881346]
- [8] Rajkumar VS, Howell K, Csiszar K, Denton CP, Black CM, Abraham DJ. Shared expression of phenotypic markers in systemic sclerosis indicates a convergence of pericytes and fibroblasts to a myofibroblast lineage in fibrosis. Arthritis Res Ther 2005; 7(5): R1113-23. [http://dx.doi.org/10.1186/ar1790] [PMID: 16207328]
- [9] Passi D, Bhanot P, Kacker D, Chahal D, Atri M, Panwar Y. Oral submucous fibrosis: Newer proposed classification with critical updates in pathogenesis and management strategies. Natl J Maxillofac Surg 2017; 8(2): 89-94. [http://dx.doi.org/10.4103/njms.NJMS 32 17] [PMID: 29386809]
- [10] Napier SS, Speight PM. Natural history of potentially malignant oral lesions and conditions: An overview of the literature. J Oral Pathol Med 2008; 37(1): 1-10.
 [http://dx.doi.org/10.1111/j.1600-0714.2007.00579.x] [PMID: 18154571]
- [11] Mehner C, Radisky DC. Triggering the landslide: The tumorpromotional effects of myofibroblasts. Exp Cell Res 2013; 319(11): 1657-62.
- [http://dx.doi.org/10.1016/j.yexcr.2013.03.015] [PMID: 23528452]
- [12] Wynn TA. Common and unique mechanisms regulate fibrosis in various fibroproliferative diseases. J Clin Invest 2007; 117(3): 524-9. [http://dx.doi.org/10.1172/JCI31487] [PMID: 17332879]

This is an open access article distributed under the terms of the Creative Commons Attribution 4.0 International Public License (CC-BY 4.0), a copy of which is available at: https://creativecommons.org/licenses/by/4.0/legalcode. This license permits unrestricted use, distribution, and reproduction in any medium, provided the

© 2024 The Author(s). Published by Bentham Open.

original author and source are credited.

 Angadi PV, Kale AD, Hallikerimath S. Evaluation of myofibroblasts in oral submucous fibrosis: Correlation with disease severity. J Oral Pathol Med 2011; 40(3): 208-13.
 [http://dx.doi.org/10.1111/j.1600-0714.2010.00995.x]
 [PMID: 21198872]

- [14] Gandhi P, Prasad U. Evaluation of myofibroblasts in oral submucous fibrosis and oral squamous cell carcinoma: The pathogenesis and correlation. Dent Res J (Isfahan) 2017; 14(5): 314-20. [http://dx.doi.org/10.4103/1735-3327.215960] [PMID: 29109745]
- [15] Wadhwan V, Venkatesh A, Reddy V, Malik S. The role of myofibroblasts in the progression of oral submucous fibrosis: A systematic review. J Oral Maxillofac Pathol 2019; 23(2): 257-66. [http://dx.doi.org/10.4103/jomfp.JOMFP_238_18] [PMID: 31516233]
- [16] Lepreux S, Guyot C, Billet F, et al. Smoothelin, a new marker to determine the origin of liver fibrogenic cells. World J Gastroenterol 2013; 19(48): 9343-50.
 - [http://dx.doi.org/10.3748/wjg.v19.i48.9343] [PMID: 24409061]
- [17] Faust I, Roch C, Kuhn J, Prante C, Knabbe C, Hendig D. Human xylosyltransferase-I – A new marker for myofibroblast differentiation in skin fibrosis. Biochem Biophys Res Commun 2013; 436(3): 449-54. [http://dx.doi.org/10.1016/j.bbrc.2013.05.125] [PMID: 23747722]
- [18] Gupta K, Metgud R, Gupta J. Evaluation of stromal myofibroblasts in oral leukoplakia, oral submucous fibrosis, and oral squamous cell carcinoma - an immunohistochemical study. J Cancer Res Ther 2015; 11(4): 893-8.

[http://dx.doi.org/10.4103/0973-1482.147700] [PMID: 26881537]

[19] Al-Daraji W, Husain E, Zelger BG, Zelger B. A practical and comprehensive immunohistochemical approach to the diagnosis of superficial soft tissue tumors. Int J Clin Exp Pathol 2009; 2(2): 119-31. [PMID: 19079647]



Puri et al.