1874-2106/22



RESEARCH ARTICLE

Anatomical Evaluation of Mandibular Premolars in Saudi Population: An *In Vivo* Cone-beam Computed Tomography Study

Mohammed Mashyakhy¹, Ahmad Jabali¹, Abdulaziz AbuMelha², Mahmoud Yahia Almasrahi³, Mubarak Ali Alshahrani³, Abdulwahab Alamir⁴, Mazen Alkahtany⁵ and Shilpa Bhandi^{1,*}

¹Department of Restorative Dental Sciences, College of Dentistry, Jazan University, Jazan, Kingdom of Saudi Arabia ²Department of Restorative Dental Sciences, College of Dentistry, King Khalid University, Abha, Kingdom of Saudi Arabia ³Ministry of Usella, Japan, Kingdom of Saudi Arabia

³Ministry of Health, Jazan, Kingdom of Saudi Arabia

⁴Department of Maxillofacial Surgery and Diagnostic Sciences, College of Dentistry, Jazan University, Jazan, Kingdom of Saudi Arabia ⁵Department of Restorative Dental Sciences, College of Dentistry, King Saud University, Riyadh, Kingdom of Saudi Arabia

Abstract:

Background:

Cone-beam computed tomography (CBCT) offers a three-dimensional (3D) image of the anatomical structures in the maxillofacial region. CBCT can provide images with sufficient spatial resolution and low radiation dose in endodontic diagnosis and treatment planning.

Objective:

This study aimed to evaluate the root canal morphology of mandibular premolars in a Saudi sub-population by showing the importance of conebeam computed tomography radiographic analysis in detecting varieties of the root canal system.

Methods:

A total of 776 mandibular first and second premolars were analyzed. Teeth that have completed root development and apical closure were included. To accurately evaluate the external and internal morphologies of the teeth, three sections (*i.e.*, the serial axial, coronal, and sagittal sections) were acquired for each tooth. Data are presented in terms of frequencies and percentages. The chi-squared test was used to determine the differences between two sides (right and left). A p-value of less than 0.05 was considered statistically significant.

Results:

Among the 397 mandibular first premolars, 99.5% had one root, 69.5% had one canal, and 29.5% had two canals. In terms of root canal configuration, 69.5%, 6.3%, 22.2%, and 0.3% of the teeth had Vertucci type I, type III, type V, and type VII canal configurations, respectively. Similarly, among the mandibular second premolars, 100% had one root, 96.8% had one canal, and 2.1% of teeth had two canals. Most of the samples (96.8%) had Vertucci type I canal configuration, and 1.6% and 0.8% of the teeth had Vertucci type III and type V canal configurations, respectively. In both groups of teeth, no statistically significant differences were observed between the right and left sides (P > 0.05).

Conclusion:

Mandibular premolars could have challenged internal morphology, and CBCT small field of view is advised in case periapical x-ray is inconclusive.

Keywords: Anatomy, CBCT, Mandibular premolars, Root canal morphology, Saudi population, 3D.

| Article History | Received: July 24, 2021 | Revised: October 28, 2021 | Accepted: December 2, 2021 |
|-----------------|-------------------------|---------------------------|----------------------------|
|-----------------|-------------------------|---------------------------|----------------------------|

1. INTRODUCTION

Precise and assertive treatment strategy is an indispensable part of root canal therapy. Diagnostic imaging assists clinicians in envisioning the dental anatomy in zones that cannot be viewed clinically. Periapical radiographs (PAs) have been considered the best diagnostic tool and thus help dentists detect the pathology and clinicians develop a treatment plan [1]. Cone-beam computed tomography (CBCT) offers a threedimensional (3D) image of the anatomical structures in the maxillofacial region. CBCT can provide images at a low radiation dose and sufficient spatial resolution for use in the

^{*} Address correspondence to this author at the Department of Restorative Dental Science, College of Dentistry, Jazan University, Jazan, Kingdom of Saudi Arabia; Tel: 0557224154; E-mail: shilpa.bhandi@gmail.com

endodontic diagnosis, planning the treatment strategy, and detecting endodontic pathology [2, 3]. Moreover, CBCT overcomes most of the shortcomings of traditional radiography, such as the 3D evaluation of root canals and the surrounding anatomy [4]. Although PA is the imaging modality of choice for endodontic patients, the limited field of view of CBCT should be considered in the initial treatment of teeth with potential extra canals and suspected complex morphology and dental anomalies [5].

The 3D view of the root canal morphology of teeth is necessary during root canal therapy for preventing missed canals and other endodontic mishaps [6]. Mandibular premolars show many anatomical variations in the number of root canals and root canal configurations, which cannot be detected in two-dimensional (2D) radiographs and orthopantomography. Internal morphology may present as fine ribbon-like canals [7] and C-shaped canals [8], which make adequate chemo-mechanical cleaning and shaping and obturation challenging for operators. Many studies evaluated mandibular first and second mandibular premolars and reported; one canal in 69.3-86%, two canals in 14-25.5% [9 -12], and three canals in 0.5% [9], and 0.4% [10] in the first premolars. While second premolar teeth, studies showed the number of root canals was one in 97.5% and two in 2.5% of the teeth studied [10], and the incidence of three root canals ranged from 0 to 0.4% [9, 10].

Age, gender, and ethnicity could be responsible for these variations [13]. Root canal morphology can have marked racial prediction, thus requiring understanding the root canal anatomies of people from various ethnic backgrounds [14]. A wide range of reviews on the root canal anatomy of Saudi Arabians featured only two studies on mandibular premolars; one utilized *in vivo* CBCT and the other *in vitro* CBCT using staining on the first mandibular premolar [15 - 17].

Thus, this research aims to evaluate the root canal morphology of mandibular premolars based on the number of roots in the tooth, the number of canals in the roots, and the canal configurations according to Vertucci's classification in the Saudi sub-population using *in vivo* CBCT. Such an investigation seems helpful to add to the body of knowledge for Saudi ethnicity. The null hypothesis was that there is no difference in the anatomy of mandibular premolars of a Saudi population in the southern region compared to other national and international studies.

2. MATERIALS AND METHODS

The database archive of the College of Dentistry of Jazan University was searched for CBCT radiographs from 2016 to 2017. A total of 208 CBCT radiographs were retrieved. These radiographs belonged to 100 males and 108 females from 17 to 59 years of age livingin Jazan City, Southern region of Saudi Arabia. Prior to the study, ethical approval from the Scientific Research-College of Dentistry, Jazan University (Ref#: CODJU-1922F) was obtained. No consent form was required from the patients because all CBCTs were retrieved retrospectively from the archive of the College of Dentistry. The study was conducted in accordance with the Helsinki Declaration of 1975, as revised in 2013. The CBCT machine used in this study was (3D Accuitomo 170 Morita; Osaka, Japan) with the following parameters: 5-8 mA, 90 Kv, exposure time of 17.5 s, and voxel size of 0.25 mm. A software imaging program (Morita's i Dixel 3D) was used to process the CBCT radiographs. A total of 776 mandibular first and second premolars (397 first and 379 second premolars) were analyzed in the present study.

The inclusion criteria were teeth with fully developed roots, closed apices, and patients of Saudi Arabian origin who generally have the same ethnic background. The exclusion criteria were teeth with root canal treatment, calcified canals, and resorbed roots. Teeth with distorted or unclear CBCT radiographs were also excluded. To accurately evaluate the external and internal morphologies of the teeth, three sections (*i.e.*, the serial axial, coronal, and sagittal sections) were acquired for each tooth. The following parameters were evaluated: the number of roots, the number of canals, and the root canal configurations according to Vertucci's classification [18] (Fig. 1). The comparison of these parameters between the right and left sides was also considered.

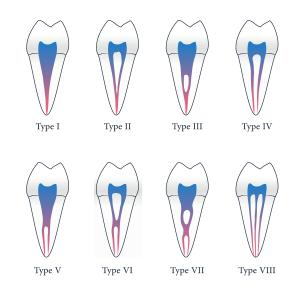

Fig. (1). Representation of Vertucci's root canal system classification.

For reliable measurements, one observer evaluated 25% of the total sample twice with an interval period of three weeks. The results of Cohen's Kappa test revealed a nearly perfect intra-examiner agreement between observations with a value of 87.5% and an asymptotic standard error of $\pm 9.2\%$.

2.1. Statistical Analysis

The data were analyzed using statistical software (SPSS V25; IBM, Chicago, IL). Descriptive statistics were presented in terms of frequencies and percentages. The Chi-squared test was used to determine the differences between both sides (right and left). The contingency coefficient option was selected for more than two categories, and a p-value of less than 0.05 was considered significant.

3. RESULTS

3.1. Mandibular First Premolars

Among the evaluated teeth, 397 were mandibular first premolars. Out of the 397 mandibular first premolars, 395 (99.5%) had one root and only 2 (0.5%) teeth had two roots. More than two-thirds of the sample (69.5%) had one canal, 117 (29.5%) had two canals, and only 4 (1.0%) teeth had three canals (Fig. **2**). Meanwhile, 276 (69.5%), 25 (6.3%), 88 (22.2%), and 1 (0.3%) teeth had Vertucci type I, Vertucci type III, Vertucci type V, and Vertucci type VII canal configurations, respectively, and 7 (1.8%) teeth had a different type of root canal configuration (Table **1**).

Table 2 shows the comparison between the right and left sides. All the mandibular first premolars (100.0%) in the left side had one root, while 99.0% (n = 196) of the teeth on the right side had one root and 1.0% (n = 2) had two roots, with no significant difference (P = 0.248) between the two sides. Similarly, no significant difference was found (P = 0.843) between the two sides in terms of the number of canals. Only two teeth on each side had three canals, while the rest had one

canal. Most of the teeth in both right and left sides, with no significant difference, had a Vertucci type I or V canal configuration, and few were found with a Vertucci type III or VII canal configuration. Five teeth on the right side and two teeth on the left side had other types of root canal configuration.

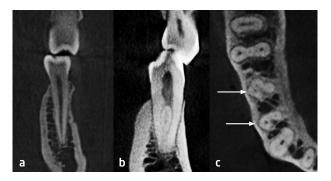

Fig. (2). CBCT slides of mandibular first and second premolars showing; **a**. coronal view of 1^{st} premolar with one canal, **b**. coronal view 1st premolar with 2 canals, **c**. axial views at mid-roots of 1^{st} premolars with 2 canals (lower arrow) and 2^{nd} premolars with 3 canals (upper arrow).

Table 1. Frequency of number of roots, number of canals, and Vertucci type among mandibular firs premolars.

| | Frequency | Percent |
|---------------------------|-----------|---------|
| Number of roots (N= 397) | | |
| 1 root | 395 | 99.5 |
| 2 roots | 2 | 0.5 |
| Number of canals (N= 397) | | |
| 1 canal | 276 | 69.5 |
| 2 canals | 117 | 29.5 |
| 3 canals | 4 | 1.0 |
| Vertucci types (N= 397) | | |
| Type I | 276 | 69.5 |
| Type III | 25 | 6.3 |
| Type V | 88 | 22.2 |
| Type VII | 1 | 0.3 |
| Other | 7 | 1.8 |

Table 2. Comparison between right and left sides among mandibular first premolars.

| | Right | Left | Р |
|---------------------------|------------|-------------|-------|
| Number of roots (N= 397) | | | |
| 1 root | 196 (99.0) | 199 (100.0) | 0.248 |
| 2 roots | 2 (1.0) | 0 (0.0) | |
| Total | 198 (49.9) | 199 (50.1) | |
| Number of canals (N= 397) | | | |
| 1 canal | 135 (68.2) | 141 (70.9) | 0.843 |
| 2 canals | 61 (30.8) | 56 (28.1) | |
| 3 canals | 2 (1.0) | 2 (1.0) | |
| Total | 198 (49.9) | 199 (50.1) | |
| Vertucci types (N= 397) | | | |

4 The Open Dentistry Journal, 2022, Volume 16

| | Right | Left | Р |
|-------------------------|------------|------------|-------|
| umber of roots (N= 397) | • | | |
| Type I | 135 (68.2) | 141 (70.9) | 0.795 |
| Type III | 12 (6.1) | 13 (6.5) | |
| Type V | 45 (22.7) | 43 (21.6) | |
| Type VII | 1 (0.5) | 0 (0.0) | |
| Other | 5 (2.5) | 2 (1.0) | |
| Total | 198 (49.9) | 199 (50.1) | |

3.2. Mandibular Second Premolars

Three hundred and seventy-nine mandibular second premolars were evaluated. All teeth (100%) had one root. Among them, 367 (96.8%) teeth had one canal, 8 (2.1%) teeth had two canals, and 4 (1.1%) teeth had three canals. Most of the sample teeth (96.8%) had Vertucci type I, and 6 (1.6%), 3 (0.8%), and 3 (0.8%) teeth had Vertucci type III, Vertucci type V, and different types of root canal configuration, respectively (Table **3**).

All teeth (100.0%) on both sides had one root. More than 90% of the teeth on both sides had one canal, and only 2 teeth on each side had three canals. However, no significant difference was found between the two sides (P = 0.753). Similarly, no significant difference (P = 0.865) was found between the right and left sides in terms of root canal configuration. More than 90% and 1.6% of the teeth on both sides had Vertucci type I and Vertucci type III canal configurations, respectively (Table 4).

Table 3. Frequency of number of roots, number of canals, and Vertucci type among mandibular second premolars.

| | Frequency | Percent |
|---------------------------|-----------|---------|
| Number of roots (N= 379) | | |
| 1 root | 379 | 100.0 |
| Number of canals (N= 379) | | |
| 1 canal | 367 | 96.8 |
| 2 canals | 8 | 2.1 |
| 3 canals | 4 | 1.1 |
| Vertucci types (N= 379) | | |
| Type I | 367 | 96.8 |
| Type III | 6 | 1.6 |
| Type V | 3 | 0.8 |
| Other | 3 | 0.8 |

Table 4. Comparison between right and left sides among mandibular second premolars.

| | Right | Left | Р |
|---------------------------|-------------|-------------|-------|
| Number of roots (N= 379) | | | |
| 1 root | 187 (100.0) | 192 (100.0) | NC |
| Total | 187 (49.3) | 192 (50.7) | |
| Number of canals (N= 379) | | | |
| 1 canal | 180 (96.3) | 187 (97.4) | 0.753 |
| 2 canals | 5 (2.7) | 3 (1.6) | |
| 3 canals | 2 (1.1) | 2 (1.0) | |
| Total | 187 (49.3) | 192 (50.7) | |
| Vertucci types (N= 379) | • | | |
| Type I | 180 (96.3) | 187 (97.4) | 0.865 |
| Type III | 3 (1.6) | 3 (1.6) | |
| Type V | 2 (1.1) | 1 (0.5) | |
| Other | 2 (1.1) | 1 (0.5) | |
| Total | 187 (49.3) | 192 (50.7) | |

| Mandibular First Premolar | | | | | | | | Mandibular Second Premolar | | | | | | | | | | | | | | | |
|---|------|--------|----------|-------|---|-------|-------|----------------------------|--------|-------|-----|------|-------|-------|--------|-------------------|-------|------|-------|-------|----|-----|------|
| Name of Researcher and Year | | Numbe | er of Ca | anals | s Vertucci's Canal Configuration Number of Canals Vertucci's Ca | | | | | | | | | | anal (| nal Configuration | | | | | | | |
| | | 1 | 2 | 3 | I | II | ш | IV | V | VI | VII | VIII | 1 | 2 | 3 | Ι | Π | ш | IV | V | VI | VII | VIII |
| Alfawaz <i>al.</i> – 2019 [16] | | 96.4% | 3.1% | 0.5% | 88% | 3.6% | 3.1% | 12% | 1.5% | - | - | 1.5% | 95.6% | 3.8% | 0.6% | 90.1% | 4.4% | 0.3% | 2.6% | 0.9% | - | - | 1.7% |
| Jang <i>et a.</i> -2019 [17 | | 78.7% | 10.3% | - | 78.8% | 2.27% | 3.19% | 0.4% | 10.9% | - | - | - | 98.4% | 1.6% | - | 98.4% | 1.4% | 0.2% | - | - | - | - | - |
| ZareJahro <i>et al.</i> – 20 [15] | | 89.47% | 10.1% | - | - | - | - | - | - | - | - | - | 97.3% | 2.19% | - | - | - | - | - | - | - | - | - |
| Vyoma <i>et al.</i> - | L | 98% | 2% | - | 94.5% | 1% | 2% | | 1.5% | | | 1% | 100% | - | - | 95% | 0.50/ | 20/ | 0.50/ | 1% | | | |
| 2016 [18] | R | 96% | 4% | - | 94.5% | 1% | 2% | - | 1.5% | - | - | 1% | 99% | 1% | - | 95% | 0.5% | 2% | 0.5% | 1% | - | - | - |
| Llena <i>et</i> al | L | 82.4% | 6% | - | 78.1% | 0.00/ | | | 10.00/ | 1 20/ | | | 82% | 17.8% | - | 90.6% | 1 00/ | | _ | 7 50/ | | | |
| 2014 [20] | R | 74,4% | 23.1% | 2.6% | | 0.270 | - | - | 12.3% | 1.3% | - | - | 94.4% | 5.6% | - | 90.0% | 1.870 | - | - | 7.5% | - | - | - |
| Chourasi al. 2017 [19] | a et | 72% | 26% | 2% | 69% | - | 8% | 4% | 16% | - | - | 2% | - | - | - | - | - | - | - | - | - | - | - |
| Present | L | 70.9% | 28.1% | 1% | 70.9% | - | 6.5% | - | 21.6% | - | - | 2% | 97.4% | 1.6% | 1% | 97.4% | - | 1.6% | - | 0.5% | - | - | 0.5% |
| study | R | 68.2% | 30.8% | 1% | 68.2% | - | 6.1% | - | 22.7% | - | - | 2.5% | 96.3% | 2.7% | 1.1% | 96.3% | - | 1.6% | - | 1.1% | - | - | 0.5% |

Table 5. Comparison of results with other studies.

4. DISCUSSION

In the present retrospective study, mandibular premolars were evaluated using CBCT to detect the internal and external morphologies, which indicate that most of the first and second premolars had one root and one canal and a complicated root canal system. The preoperative diagnosis of endodontic cases includes clinical examination and diagnostic imaging as an essential aid [19]. Precise radiographic imaging helps clinicians reach a better diagnosis by obtaining a better view of the root canal anatomy. Many methods have been used to study the root canal configuration, including the use of dye, the clearing of teeth [20], injecting the teeth with radiopaque contrast media, and taking digital radiography [21]. In the above studies, teeth were extracted, and the samples were irreversibly destroyed; consequently, the results could not be produced or analyzed again [22]. In addition, traditional 2D radiographs, like the widely used intra-oral periapical radiographs, have limited diagnostic potential as they are difficult to understand, particularly when the anatomy and the background pattern are intricate [23]. Thus, diagnostic tools, like CBCT, which can provide precise 3D image quality with low radiation exposure, are necessary. Compared with conventional radiographs, CBCT exhibits superior image reliability and delivers images of soft and hard tissues [24]. Thus, in the present study, CBCT was used to analyze the root canal morphology of mandibular premolars in the Saudi Arabian sub-population. A detailed comparison of our results and those of other studies is presented in Table 5.

4.1. Mandibular First Premolars

According to the present study, 99.5% of the mandibular first premolars had one root and 69.5% of the premolars had one canal, indicating that majority of the mandibular first

premolars had one canal. This finding is consistent with the results of the studies conducted by Zare Jahromi et al. on the Iranian population [25], Alfawaz et al. on the Saudi population [16], Jang et al. on the Korean population [26], Vyoma et al. on the Indian population [27], Chourasia et al. on Southern Saudi Arabian sub-population [17], and Llena et al. on Spanish population [1]. The studies mentioned above also revealed that the number of first premolars with two canals was lower than that of the first premolars with one canal, which is consistent with the finding of the present study in which only 29.5% of the mandibular first premolars had two canals. Similarly, the mandibular first premolars with three canals account only for 1% of the total sample size in our study, but those in the studies by Chourasia et al. on the Southern Saudi Arabian subpopulation [17] and Llena *et al.* on the Spanish population [1] accounted for 2% and 2.6% of the sample size, respectively. In a few studies, the mandibular first premolars with three canals were reported to be 0 and 0.5% in the Iranian and Saudi populations [16, 25]. Vertucci's classification of canal configuration in the present study reveals that 69.5%, 6.3%, 22.2%, and 0.3% of the mandibular first premolars had Vertucci type I, type III, type V, and type VII canal configurations, and 1.8% had a different canal configuration, which is not described by Vertucci's classification and can be addressed by a different classification system, like that of Ahmed et al. [28].

The comparison of this study's results with those of other studies indicates that the majority of the canals have a Vertucci type I canal configuration [1, 16, 17, 26, 27]. Some studies also reported the presence of type III canal configuration in mandibular first premolars [16, 17, 26]. Chourasia *et al.* reported the highest percentage of type III canal configuration of 8% in a study conducted on the Southern Saudi Arabian sub-

population [17]. The next highest percentage of type III canal configuration was reported in our study, that is, 6.1% to 6.5%. In the Indian and Korean populations, the percentages are 2% and 3.19%, respectively [26, 27].

In the present study, we also compared the mandibular first premolars on the contralateral sides in terms of the number of canals and Vertucci's classification for canal configuration. The mandibular first premolars on the right side reported a higher presence of two canals (*i.e.*, 30.8%) than those on the left side (*i.e.*, 28.1%), but the difference was insignificant. The findings are consistent with those of a study on the Malaysian population using the same methodology [29].

In terms of canal configuration, mandibular first premolars to the left showed 70.9% of Vertucci's type I configuration, 6.5% showed type III configuration, and 21.6% showed type V configuration. Similarly, on the right side, 68.2% of mandibular first premolars had Vertucci's type I configuration, 6.1% showed type III configuration, and 22.7% showed type V configuration. This type of comparison was done for the first time in our study. In a few studies, the only number of canals was compared in contralateral premolars, but the comparison in terms of Vertucci's classification has not been reported [1, 27].

4.2. Mandibular Second Premolars

In the present research, an assessment of the mandibular second premolar was also done. It was observed that 100% of mandibular second premolars had one root and 96.8% had one canal, which indicates that most mandibular second premolars had 1 canal. This finding was in accordance with the results of studies conducted by Zare Jahromi *et al.* on the Iranian population [25], Alfawaz *et al.* on the Saudi population [16], Jang *et al.* on the Korean population [26], Vyoma *et al.* on the Indian population [27], Chourasia *et al.* on the Saudi Arabian southern region sub-population [17], and Llena *et al.* on the Spanish population [1].

In all the above-stated research, it was also observed that 2nd premolars with 2 canals were reasonably lesser than 2nd premolars with 1 canal. This was observed in the present study also wherein only 2.1% of mandibular second premolars consisted of 2 canals. Likewise, in our study, mandibular second premolars with 3 canals accounted for only 1.1% of the total sample size but conferring to the study conducted by Llena et al. on the Spanish population [1], mandibular second premolars with 3 canals accounted for 0% of the sample size. When categorized by Vertucci's classification of canal configuration, it was observed in the present study that 96.8% of mandibular second premolars had Vertucci's type I canal configuration, 1.6% had type III canal configuration, 0.8% had type V canal configuration, 0.8% had type VII canal configuration, and 0.8% had different canal configuration that is not described in Vertucci's classification. When this result was compared with other studies, it was witnessed that in all studies majority of the canals had Vertucci's type I canal configuration [1, 16, 26, 27]. Few studies also reported the presence of type III canal configuration in mandibular first premolars [16, 17, 26]. The highest percentage of type III canal configuration was reported to be 2% in a study conducted by Vyoma et al. on the Indian population [27]. The next highest

percentage of type III canal configuration was reported in our study, which was 1.6%.

The mandibular second premolars on the contralateral sides were also evaluated in terms of the number of canals and Vertucci's classification for canal configuration. The mandibular second premolars on the right side reported a higher presence of two canals (*i.e.*, 2.7%) than those on the left side (*i.e.*, 1.6%). In terms of canal configuration, 97.4%, 1.6%, and 0.5% of the mandibular second premolars in the left side exhibited Vertucci's type I, type III, and type V configurations, respectively. Similarly, 96.3%, 1.6%, and 1.1% of the mandibular second premolars on the right side have Vertucci's class I, type III, and 1.1% type V configurations, respectively. Our results are consistent with those of the study on the Malaysian population [29], with no statistically significant difference between the right and left sides.

The null hypothesis was accepted, and the results of the present investigation fell within the range of national and international studies.

This study has some limitations, including the sample size, which could result from having data from only one city. However, it added to the body of knowledge in the Saudi population since limited studies were found. Also, the results show the importance of CBCT in detecting the root canal system precisely regardless of the limitations. A similar study could be conducted with a larger sample size from all regions of Saudi Arabia to improve the accuracy of the results.

CONCLUSION

The results of the present study indicate that majority of the first and second mandibular premolars have one root with one canal. Some variations were observed and verified by a small field of view CBCT during treatment planning when 2D periapical- radiography could not provide enough details for a more predictable outcome.

ETHICAL APPROVAL AND CONSENT TO PARTICIPATE

Prior to the study, ethical approval from the Scientific Research-College of Dentistry, Jazan University (Ref#: CODJU-1922F) was obtained.

HUMAN AND ANIMAL RIGHTS

No animals were used in this research. All human research procedures were followed in accordance with the ethical standards of the committee responsible for human experimentation (institutional and national), and with the Helsinki Declaration of 1975, as revised in 2013.

CONSENT FOR PUBLICATION

No consent form was required from the patients because all CBCTs were retrieved retrospectively from the archive of the College of Dentistry.

AVAILABILITY OF DATA AND MATERIALS

The data supporting the findings of the article is available from the corresponding author [S.B], upon a reasonable request.

FUNDING

None.

CONFLICT OF INTEREST

The authors declare no conflict of interest, financial or otherwise.

ACKNOWLEDGEMENTS

Declared none.

REFERENCES

- Llena C, Fernandez J, Ortolani PS, Forner L. Cone-beam computed tomography analysis of root and canal morphology of mandibular premolars in a Spanish population. Imaging Sci Dent 2014; 44(3): 221-7.
 - [http://dx.doi.org/10.5624/isd.2014.44.3.221] [PMID: 25279343]
- [2] Lo Giudice R, Nicita F, Puleio F, et al. Accuracy of periapical radiography and CBCT in endodontic evaluation. Int J Dent 2018; 20182514243
 - [http://dx.doi.org/10.1155/2018/2514243] [PMID: 30410540]
- [3] Portelli M, Militi A, Lo Giudice A, et al. 3D assessment of endodontic lesions with a low-dose CBCT protocol. Dent J 2020; 8(2)E51 [http://dx.doi.org/10.3390/dj8020051] [PMID: 32414199]
- [4] Durack C, Patel S, Davies J, Wilson R, Mannocci F. Diagnostic accuracy of small volume cone beam computed tomography and intraoral periapical radiography for the detection of simulated external inflammatory root resorption. Int Endod J 2011; 44(2): 136-47. [http://dx.doi.org/10.1111/j.1365-2591.2010.01819.x] [PMID: 21083575]
- [5] AAE and AAOMR joint position statement: Use of cone beam computed tomography in endodontics 2015 update. Oral Surg Oral Med Oral Pathol Oral Radiol 2015; 120(4): 508-12. [http://dx.doi.org/10.1016/j.oooo.2015.07.033] [PMID: 26346911]
- [6] Gulabivala K, Aung TH, Alavi A, Ng YL. Root and canal morphology of Burmese mandibular molars. Int Endod J 2001; 34(5): 359-70.
 [http://dx.doi.org/10.1046/j.1365-2591.2001.00399.x] [PMID: 11482719]
- [7] Hargreaves K, Berman L. Cohen's pathway of the pulp. Textbook of Endodontics 2014; pp. 246-6.
- [8] Chaintiou Piorno R, Consoli Lizzi EP, Gualtieri AF, Rodríguez PA. C-Shaped canal system in mandibular premolars evaluated by cone-beam computed tomography in a population of the Autonomous City of Buenos Aires, Argentina. Arch Oral Biol 2021; 123: 105040. [http://dx.doi.org/10.1016/j.archoralbio.2021.105040] [PMID: 33454421]
- [9] Zillich R, Dowson J. Root canal morphology of mandibular first and second premolars. Oral Surg Oral Med Oral Pathol 1973; 36(5): 738-44.
- [http://dx.doi.org/10.1016/0030-4220(73)90147-3] [PMID: 4518037]
 [10] Vertucci FJ. Root canal morphology of mandibular premolars. J Am Dent Assoc 1978; 97(1): 47-50.
 - [http://dx.doi.org/10.14219/jada.archive.1978.0443] [PMID: 277575]
- [11] Pineda F, Kuttler Y. Mesiodistal and buccolingual roentgenographic investigation of 7,275 root canals. Oral Surg Oral Med Oral Pathol 1972; 33(1): 101-10.
- [http://dx.doi.org/10.1016/0030-4220(72)90214-9] [PMID: 4500261]
 [12] Green D. Double canals in single roots. Oral Surg Oral Med Oral Pathol 1973; 35(5): 689-96.
- [http://dx.doi.org/10.1016/0030-4220(73)90037-6] [PMID: 4512513] [13] Weine FS, Hayami S, Hata G, Toda T. Canal configuration of the

mesiobuccal root of the maxillary first molar of a Japanese subpopulation. Int Endod J 1999; 32(2): 79-87. [http://dx.doi.org/10.1046/j.1365-2591.1999.00186.x] [PMID:

[http://dx.doi.org/10.1046/j.1365-2591.1999.00186.x] [PMID: 10371900]

- [14] Cleghorn BM, Christie WH, Dong CCS. The root and root canal morphology of the human mandibular first premolar: A literature review. J Endod 2007; 33(5): 509-16. [http://dx.doi.org/10.1016/j.joen.2006.12.004] [PMID: 17437863]
- [15] Ahmad I. Root and root canal morphology of Saudi Arabian permanent dentition. Saudi Endod J 2015; 5(2): 99-9. [http://dx.doi.org/10.4103/1658-5984.155446]
- [16] Alfawaz H, Alqedairi A, Al-Dahman YH, et al. Evaluation of root canal morphology of mandibular premolars in a Saudi population using cone beam computed tomography: A retrospective study. Saudi Dent J 2019; 31(1): 137-42. [http://dx.doi.org/10.1016/j.sdentj.2018.10.005] [PMID: 30723367]
- [17] Chourasia H, Boreak N, Tarrosh M, Mashyakhy M. Root canal morphology of mandibular first premolars in Saudi Arabian southern region subpopulation. Saudi Endod J 2017; 7(2): 77-81.
- [18] Vertucci FJ. Root canal anatomy of the human permanent teeth. Oral Surg Oral Med Oral Pathol 1984; 58(5): 589-99.
- [http://dx.doi.org/10.1016/0030-4220(84)90085-9] [PMID: 6595621]
 [19] Okazaki K, Malek M, Chugal N, Lin LM. Diagnosis of pulpal and periradicular disease.Endodontic Prognosis. Springer International Publishing 2017; pp. 29-42.

[http://dx.doi.org/10.1007/978-3-319-42412-5 3]

- [20] Weng XL, Yu SB, Zhao SL, et al. Root canal morphology of permanent maxillary teeth in the Han nationality in Chinese Guanzhong area: A new modified root canal staining technique. J Endod 2009; 35(5): 651-6.
- [http://dx.doi.org/10.1016/j.joen.2009.02.010] [PMID: 19410077]
 [21] Scarfe WC, Fana CR Jr, Farman AG. Radiographic detection of accessory/lateral canals: Use of RadioVisioGraphy and Hypaque. J

Endod 1995; 21(4): 185-90. [http://dx.doi.org/10.1016/S0099-2399(06)80563-7] [PMID: 7673818]

[22] Nikoloudaki GE, Kontogiannis TG, Kerezoudis NP. Evaluation of the root and canal morphology of maxillary permanent molars and the incidence of the second mesiobuccal root canal in greek population using cone-beam computed tomography. Open Dent J 2015; 9(1): 267-72.

[http://dx.doi.org/10.2174/1874210601509010267] [PMID: 26464594]
 [23] Kundel HL, Revesz G. Lesion conspicuity, structured noise, and film

- reader error. AJR Am J Roentgenol 1976; 126(6): 1233-8. [http://dx.doi.org/10.2214/ajr.126.6.1233] [PMID: 179387]
- [24] Agrawal JM, Agrawal MS, Nanjannawar LG, Parushetti AD. CBCT in orthodontics: The wave of future. J Contemp Dent Pr 14(1): 153-7.
- [25] Zare Jahromi M, Mehdizade M, Shirazizade Z, Poursaeid E. Evaluation of mandibular premolars root canal morphology by cone beam computed tomography. Casp J Dent Res 2018; 7(1): 58-63.
- [26] Jang YE, Kim Y, Kim B, Kim SY, Kim HJ. Frequency of non-single canals in mandibular premolars and correlations with other anatomical variants: An *in vivo* cone beam computed tomography study. BMC Oral Health 2019; 19(1): 272.
- [http://dx.doi.org/10.1186/s12903-019-0972-5] [PMID: 31801495]
 [27] Vyoma S, Rupal V, Shraddha C, Zarna S, Pruthvi P, Kinha T. Evaluation of root and agail morthology of mandibular promology in
- Evaluation of root and canal morphology of mandibular premolars in urban indian population: An *In-vivo* cone beam computed tomographic study. Int J Med Dent Sci 2016; 5(2): 1214. [http://dx.doi.org/10.19056/ijmdsjssmes/2016/v5i2/100610]
- [28] Ahmed HMA, Dummer PMH. A new system for classifying tooth,
- root and canal anomalies. Int Endod J 2018; 51(4): 389-404. [http://dx.doi.org/10.1111/iej.12867] [PMID: 29023779]
- [29] Pan JYY, Parolia A, Chuah SR, Bhatia S, Mutalik S, Pau A. Root canal morphology of permanent teeth in a Malaysian subpopulation using cone-beam computed tomography. BMC Oral Health 2019; 19(1): 14.

[http://dx.doi.org/10.1186/s12903-019-0710-z] [PMID: 30642318]

© 2024 The Author(s). Published by Bentham Open.



This is an open access article distributed under the terms of the Creative Commons Attribution 4.0 International Public License (CC-BY 4.0), a copy of which is available at: https://creativecommons.org/licenses/by/4.0/legalcode. This license permits unrestricted use, distribution, and reproduction in any medium, provided the original author and source are credited.