

CLINICAL TRIAL STUDY

Effect of Different Desensitizing Protocols on Pulp Inflammatory Responses in Whitened Teeth: A Randomized Clinical Trial

Antonia Patricia Oliveira Barros¹, Raissa Pinheiro de Mendonça², Cristiane de Melo Alencar³, João de Jesus Viana Pinheiro², Cláudia Pires Rothbarth³, Sérgio de Melo Alves Júnior² and Cecy Martins Silva^{3,*}

¹Department of Restorative Dentistry, São Paulo State University, Araraquara, SP, Brazil ²Department of Pathology and Immunohistochemistry, Faculty of Dentistry, Federal University of Pará, Belém, PA, Brazil ³Department of Dental Materials of the Graduate Program in Dentistry, Federal University of Pará, Belém, PA, Brazil

Abstract:

Purpose:

This randomized controlled, blind clinical trial evaluated the efficacy of different desensitizing protocols in preventing pulp inflammation after whitening treatment with hydrogen peroxide (HP) at 35% (Whiteness HP 35%).

Materials and Methods:

Thirty healthy third human molars extracted by orthodontic indication were randomized and allocated into five groups (n=5): NC (negative control): without intervention; PC (positive control): HP; PBM: HP + photobiomodulation with a Watts LASER; CPP: HP + casein phosphopeptide amorphous calcium phosphopeptide (CPP-ACP); and NANO: HP + nano-hydroxyapatite. The in-office whitening was performed in two sessions with a single 45 minutes application at an interval of 48 hours. Pulp tissues were extirpated for immunohistochemical analysis. Immunoreaction for activated caspase-3 was observed, and images were acquired using an Axio Scope A1 microscope. The Kruskal-Wallis test was used to evaluate the immunoexpression of caspase-3.

Results:

Comparisons between the PC and NC groups revealed a statistically significant difference (p<0.05) for the analysis of caspase-3 immunoexpression. A statistically significant difference (p<0.05) was also observed for the CPP and PBM groups in relation to the PC.

Conclusion:

Photobiomodulation and CPP-ACP are promising alternatives to minimize pulpal inflammation induced by tooth whitening.

Clinical Trial Registration Number:

NCT04548674.

Keywords: Therapies, Caspase-3, Immunohistochemistry, Randomized controlled clinical trial, Tooth whitening, Sensitivity.

Article History Received: September 18, 2022	Revised: March 09, 2023	Accepted: March 25, 2023
----------------------------------------------	-------------------------	--------------------------

1. INTRODUCTION

In-office tooth whitening is a conservative and effective aesthetic treatment protocol that fulfills patients' desires for a whiter smile [1]. However, the use of hydrogen peroxide (HP) in high concentrations can result in side effects in dental tissues [2]. The active concentration of HP ranges from 20% to 40% [3]. Its high concentration can trigger potential pulp damage and cause a reversible inflammatory condition [4], as it is a considerable cytotoxic irritant to pulp tissue [5], causing dental sensitivity reported by patients as sharp and acute pain.

Tooth sensitivity during and after whitening has been associated with the fast entry of the whitening agent through the tooth surface until it reaches the pulp [6]. Contact with the aggressive agent can lead to an inflammatory reaction, characterized by the release of cell-derived factors, such as

^{*} Address correspondence to this author at the Department of Dental Materials of the Graduate Program in Dentistry, Federal University of Pará, Avenue Augusto Corrêa nº 1, Guamá, Belém, PA 66075-110, Brazil; Tel.: +55 (91) 99132521269; E-mail: cecymsilva@gmail.com

adenosine triphosphate (ATP) [5], neuropeptides and prostaglandins, which in turn sensitize the pulp nociceptors, allowing the perception of pain by the patient [7]. Additionally, the inflammatory process is usually associated with vasodilatation and increased pulpal blood flow [8]. Some desensitizing therapies have been used to minimize post-whitening sensitivity [9].

Photobiomodulation (PMB) is a desensitizing therapy with the capacity to promote the regeneration of injured tissues, in addition to analgesic, anti-inflammatory, and biomodulatory properties [10], with effective action in the control of dental sensitivity [11].

Amorphous calcium phosphopeptide-phosphate casein nanocomplexes (CPP-ACP) acts as a calcium and phosphate reservoir when incorporated into the dental plaque and tooth surfaces [12]. It acts to reduce demineralization and promote remineralization in the tooth enamel [13].

Nano-hydroxyapatite (NANO) is a biocompatible material widely used in dental remineralization [14]. Its use in clinical practice as desensitizing therapy has demonstrated great efficacy [15].

Caspases are cysteine proteases that are essential in programmed cell death and inflammation [5]. Among them, caspase-3 is an apoptotic executor that, after activation by caspase-8 or -9, cleaves many other functionally critical proteins inside the cell, leading to apoptosis [6]. Many therapies, including cytotoxic drugs, radiotherapy, or immunotherapy, can cause cell death by caspase-3 activation [16]. This protease is present in the cells of various tissues of the human body, including the dental pulp cells, and its high immunoexpression can flag an inflammatory process [4], with consequent pain, acting as an indicator of extrinsic aggression to the cell that leads to apoptosis [17] Thus, the activation of caspase-3 can be used as a marker to control a treatment that harms these cells, such as the whitening treatment.

This randomized clinical trial evaluated the efficacy of different desensitizing therapies in preventing pulp inflammation after a whitening treatment with HP at 35%. According to the authors' best knowledge, no previous clinical trial has evaluated the potential of these desensitizing protocols

in preventing pulp inflammation. The following null hypothesis was tested: H01 - there is no difference in protein immunoexpression between the treatment groups (photobiomodulation, HP + casein phosphopeptide amorphous calcium phosphopeptide (CPP-ACP), and nano-hydroxyapatite) in relation to the controls after tooth whitening.

2. MATERIALS AND METHODS

2.1. Ethical Aspects

This clinical trial followed the recommendations described by the Consolidated Standards of Reporting Trials [18]. The research ethics committee of the Oncological Research Center of the Federal University of Pará reviewed and approved the trial under number 3.507.272. This study was registered in the Clinical Trial Registry (http://www.ClinicalTrials.gov) under the protocol (NCT04548674). According to the Declaration of Helsinki, all research participants signed an informed consent form [19].

2.2. Study Design

This study was a randomized blind clinical trial conducted at the Federal University of Pará from February 2021 to December 2021.

2.3. Inclusion and Exclusion Criteria

All participants included in this study were recruited using advertisements placed on notice boards located in the university buildings and were examined and selected based on the following inclusion criteria: age 20-26 years; lower third molars class I position A (Fig. 1); upper third molars in position A (third molar occlusally at the same level or below the neighbouring tooth) and horizontal (the long axis of the upper third molar perpendicular to the upper second molar), according to the classification by Pell & Gregory [20]; absence of caries and enamel fracture; absence of periodontal disease; extraction of third molars for orthodontic reasons; and no allergy to the anaesthetic. The exclusion criteria were calcification in the middle third of the root; drug users or smokers; previous whitening; root apex with incomplete formation, and systemic problems that would render the surgery non-feasible.

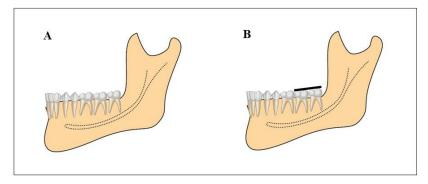

Fig. (1). Schematic drawing of the classification of the position of the lower third molar according to Pell & Gregory [20]. (A) Third molar positioned completely outside the mandibular branch. (B) The occlusal plane of the third molar is higher or at the same level as the occlusal plane of the second molar.

Groups (n=30)	Whitening Treatment	Desensitizing Treatment
NC (Negative Control)		
PC (Positive Control)	(FGM, Joinville, SC, Brazil)	
PMB (Photobiomodulation Group)		Application of LASER - Photon lase III (DMC Equipment, São Carlos, SP, Brazil)
CPP (CPP-ACP Group)		CPP-ACPF application - MI paste plus (GC America, Recaldent [®] , Alsip, IL, USA)
NANO (Nanohydroxyapatite Group)		Application of Nanohydroxyapatite - Desensitize Nano P (FGM, Joinville, SC, Brazil)

2.4. Calculation of Sample Size

The calculation of sample size was based on a previous pilot trial using G Power 3.1 software (Heinrich-Heine-Universität, Düsseldorf, Germany). The calculation was made considering a test power of 80%, a significance level of 5%, and 20% sample loss at the end of the trial. Thus, 30 third molars were included in the randomization.

2.5. Randomization and Allocation Concealment

A researcher not involved in the intervention or evaluation generated a random list in the BioEstat 5.0 software (Civil Society, Mamirauá, Pará, Brazil). The participants were defined as a block in the randomization process, and the treatment sequence (placebo or desensitizing treatment) was randomly defined for each block using a site freely available online (www.sealed.envelope.com). The sequence was inserted in sealed envelopes, numbered from 1 to 30, which were opened by the operator only at the time of the intervention. The patients were numbered according to the enrolment sequence.

2.6. Blinding

In this blinded study, the evaluators of the histological slides for analysis of the degree of pulp inflammation and immunohistochemistry were unaware of the groups to which each slide belonged and the statistical analysis of the results. The research relied on a single operator to perform the whitening, desensitizing, and exodontia throughout the clinical phase of the study.

2.7. Study Intervention

During this 5-day clinical trial, all participants received prophylaxis on all teeth before the initiation of the study, using fluoride-free prophylactic paste (NuPro Supremo, Dentsply, Nova York, PA, USA) to remove stains and outer plaques, in addition to a kit containing fluoride-free paste, a toothbrush with soft bristles (Soft ORAL-B, Sao Paulo, Brazil), dental floss and written instructions on ways to use the material. The in-office whitening treatment was performed in two 45 minutes sessions using HP at 35% (Whiteness HP FGM, Joinville, SC, Brazil) at a 48 hours interval. A Top Dam photopolymerized resin barrier (FGM, Joinville, SC, Brazil) was applied to the gingival tissue around the third molar to be extracted. The whitening gels were mixed and applied to the vestibular surfaces with an average thickness of 1 mm. The eligible third molars (n=6) were allocated to five groups according to the corresponding desensitizing treatment in this study.

2.8. Desensitizing Treatment

Immediately after each whitening treatment session, the photobiomodulation (PBM), CPP, and nano-hydroxyapatite (NANO) groups received the corresponding desensitizing treatment described in Table 1.

2.9. Exodontia of Third Molars

The molars were extracted 48 hours after the end of the second whitening session. Before exodontia, panoramic radiographs, complete blood count, coagulation profile, and blood glucose were recorded for all volunteers. The anaesthetic used was mepivacaine HCl 2% with adrenaline 1:100.000 (Nova DFL, Jacarepaguá, RJ, Brazil). For exodontia of the upper third molars, the upper posterior alveolar nerve and the upper palate were anesthetized, while in the lower third molars, field blockade of the lower alveolar, oral, and lingual nerves was performed. A no. 9 Molt periosteal elevator (Quinelato, São Paulo, SP, Brazil) was used for exodontia of the third molars to detach the dental papillae between the teeth, together with a straight Seldin elevator (Quinelato, São Paulo, SP, Brazil) to move the root of the alveolus. Forceps 18L, 18R, and 17 (Quinelato, São Paulo, SP, Brazil) were used for the exodontia of the teeth in the left maxillary quadrant, right maxillary quadrant, and mandibular quadrants, respectively. Following this, irrigation of the surgical cavity was performed, and extraction site was approximated using x-stitch sutures with 3-0 silk (Shalon, Sertix, Brazil), which was removed after 7 days. After the surgery, oral Ibuprofen 600 mg (Glaxo Smith Kline Brazil Ltd., Rio de Janeiro, RJ, Brazil) every 8 hours for 4 days and Paracetamol 750 mg (Glaxo Smith Kline Brazil Ltd., Rio de Janeiro, RJ, Brazil) were prescribed.

2.10. Laboratory Procedures

2.10.1. Sample Preparation

Immediately after exodontia, the teeth were sectioned at the level of the cervical third of the roots using a diamond tip no. 2136 (KG Sorensen Ind. Com. Ltd., São Paulo, SP, Brazil), coupled to a refrigerated handpiece. Then, the coronary portion was immersed in a fixative solution (formaldehyde at 10% with pH 7), presenting a volume 20 times the histological specimen under analysis, where it remained for 48 hours. To remove the pulp tissue, grooves were made in the vestibular-lingual and mesial-distal directions, perpendicular to the pulp surface, with a diamond tip no. 4219 (KG Sorensen, São Paulo, SP, Brazil) at high speed (Vaz *et al.*, 2016) [21]. To preserve the pulp tissue, the enamel/dentin fragments were removed using a mini Ochsenbein chisel (Hu-Friedy, Rio de Janeiro, RJ, Brazil). The pulp tissues were re-immersed in the fixative solution until the histological processing. This preparation of the human pulp tissue samples was performed per the methodology proposed by Vaz *et al.* (2016) [21].

2.10.2. Immunohistochemistry

Thirty cases of tooth pulp were formalin-fixed, and paraffin-soaked tissues were recovered for immunohistochemistry. Three-micron sections were obtained and mounted on StarFrost[®] slides (Knittel, Berlin, Germany, DE). The sections were depilated in xylene and rehydrated in graduated solutions of ethanol. The antigen was recovered in the Pascal chambers (Dako, Carpinteria, CA, USA) for 30 minutes. The sections were immersed in HP at 3% in methanol for 20 min to inhibit endogenous peroxidase activity and then blocked using bovine serum albumin at 1% (Sigma Chemical Corp., San Luis, Missouri, USA) in phosphate-buffered saline solution for 1 hour. The tissue sections were incubated with primary anti-caspase 3/CPP32 antibodies (Biosystems, Whittier, CA, USA) at a dilution of 1:150 and incubated for 1hour at room temperature. The primary antibodies were diluted in antibody diluent solution (Dako, Carpinteria, CA, USA) and the sections were incubated for 30 minutes with a polymer marked with horseradish peroxidase without biotin of the Advance Detection System (Dako, Carpinteria, CA, USA). Diaminobenzidine (Sigma Chemical Corp., San Luis, Missouri, USA) was used as the chromogen and the sections were contrasted using Mayer's hematoxylin (Sigma Chemical Corp., San Luis, Missouri, USA). Oral squamous cell carcinoma samples were used as a positive control. The replacement of specific primary antibodies with nonimmune serum served as a negative control for all the samples. This protocol was adapted per the study by Kumamoto et al. (2001) [22].

2.10.3. Evaluation by Immunostaining

Immunostaining was performed for caspase-3. Six randomly selected light field images of each sample were obtained using an Axio Scope A1 microscope (Carl Zeiss, Germany) equipped with a colour charged-couple device camera (AxioCam MRc; Carl Zeiss). All images were taken using the same magnification (40×). Areas of diaminobenzidine staining were separated and segmented using the colour deconvolution plugin, written by Gabriel Landini (Landini & Perryer, 2009) [23], in the ImageJ public domain software developed by Wayne Rasband (NIMH, NIH, Bethesda, MD, USA, http://rsbweb.nih.gov/ij/). After image segmentation, the total epithelial area was evaluated and the percentages of the stained areas in all the samples were analyzed.

2.11. Statistical Analysis

Data were analyzed using BioStat 5.3 software. For comparison between groups of caspase-3 immunoexpression, the Kruskal-Wallis Test and Dunn's post-test were conducted for non-parametric samples. The G-test was used to analyze the demographic characteristics of the participants. The significance level was 5% for all tests.

3. RESULTS

3.1. Participants

A total of 27 participants were evaluated, with 18 of them being randomized, treated, and followed up, as illustrated in Fig. (2). Thirty pulps, removed from third molars, were analyzed using immunohistochemistry.

3.2. Demographic Characteristics

The demographic characteristics of the 18 participants who completed the study are described in Table 2. In the final sample, there was a higher proportion of male participants (N=11; 61.11%) than female participants (N=7; 38.89%). The mean age of the participants was 23.44 (standard deviation=2.87; variation=20–26) years. On comparison of the different treatment groups, no significant difference was detected in any of these characteristics (p>0.05).

3.3. Caspase-3 Immunoexpression

All the samples showed caspase-3 immunoexpression, predominantly in the cytoplasm of the dental pulp cells, and nuclear expression was sometimes also observed (Fig. 3).

Table 2. Demographic characteristics of the research particip	ants.
---------------------------------------------------------------	-------

Groups	NC	РС	PBM	СРР	NANO	
	(N=4/n=6)	(N=4/n=6)	(N=3/n=6)	(N=4/n=6)	(N=3/n=6)	- p
			Sex N (%)			
Feminine	2 (50)	2 (50)	1 (33.33)	1 (25)	1 (33.3)	0.4792*
Masculine	2 (50)	2 (50)	2 (66.67)	3 (75)	2 (66.67)	
			Age, Years			•
Mean	22.60	22.68	24	22.30	24.60	0.4251*
Interval	22-25	20-26	23-25	20-22	21-26	

Note: *G-test

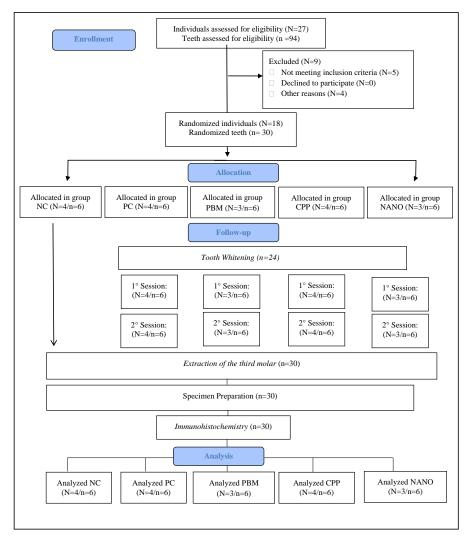

Fig. (2). Flow diagram of the study.

Table 3. P-value of the comparison of treatments with control groups in the analysis of caspase-3 immunoexpression.

Comparison of Groups	p-value
NC × PC	< 0.05
NC × PBM	0.731
NC × CPP	0.952
NC × NANO	0.622
PC × PBM	< 0.05
PC × CPP	< 0.05
PC × NANO	0.543

Note: NC: negative control (median = 2.841). PC: positive control (median = 6.022). PBM: photobiomodulation (median = 0.685). CPP: calcium phosphate and amorphous calcium phosphate (median = 2.242). NANO = nanohydroxyapatite (median = 6.813). Kruskal-Wallis test (H = 37.4486; p < 0.0001) and Dunn's post-test.

On comparison among treatments (PBM, CPP, and NANO groups) and control groups for caspase-3 immunoexpression analysis (Table 3), there was a statistically significant difference (p<0.05) between the group that received whitening only (PC) and the non-intervention group (NC); PC group and

the group that received PBM and PC group and the group that received treatment with calcium phosphate and amorphous calcium phosphate (CPP). There was no statistically significant difference between the NC and treatment groups; and the PC group and the group that received treatment with NANO.

Oliveira Barros et al.

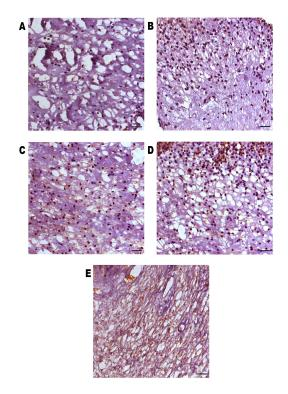

Fig. (3). Caspase-3 immunoexpression in dental pulp after bleaching treatment and desensitizing protocols. (A) No intervention (negative control). (B) Hydrogen peroxide + photobiomodulation with a Watts LASER (PBM). (C) Hydrogen peroxide + calcium phosphate and amorphous calcium phosphate (CPP). (D) Hydrogen peroxide + nanohydroxyapatite (NANO). (E) Hydrogen peroxide (positive control). Immunoperoxidase. Scale: 20 um.

4. DISCUSSION

Clinical trials [24, 25] and *in vitro* studies [26 - 28] that investigated the effect of whitening on the dental pulp reported changes in the pulp tissue caused by the penetration of HP during whitening treatment [29].

HP penetrates the cell membrane, alters cell viability, and induces apoptosis in dental pulp cells [30] where a higher concentration of HP can cause necrosis in the pulp and prolonged effects on the apoptotic process and lower concentrations lead to inflammation, cell proliferation, and apoptosis, with reduction of these processes over time [31]. High caspase-3 immunoexpression can signal this inflammatory process, which is consequently painful for the patient soon after the procedure, acting as an indicator of extrinsic aggression to the cell that leads to apoptosis [17]. Immunohistochemical analysis was used in this study to detect caspase-3 protein, an important finding since it is the first clinical trial to evaluate this protein in human pulp in teeth bleached after different desensitization protocols. A statistically significant difference was observed for caspase-3 immunoexpression between the NC and PC groups, with higher protein expression in the PC group, treated with HP at 35% only, confirming the results by Wu et al. (2013) [32]. Caspase-3 expression in the study, therefore, represented a parameter to indicate the presence of apoptosis in the pulp cells.

Therapy using PBM with the infrared light spectrum and wavelength variation between 810 nm and 830 nm has been associated with inhibition of the proliferative rate of some cell

types [33]. Studies have shown that PBM acts on cells through a main photoreceptor, cytochrome c oxidase, a terminal enzyme of the mitochondrial electron transport chain that plays a vital bioenergetic role in the cell [34, 35]. The absorption of photons by cytochrome c oxidase leads to the electronically excited state, stimulating the respiratory chain. Hence, there is an increase in the electrical potential of the membrane, and greater oxidative metabolism, resulting in the greater synthesis of ATP and reactive oxygen species (ROS) [36]. ROS resulting from the activation of the respiratory chain can have beneficial or harmful effects. According to Huang et al. (2009) [37], low levels of ROS are associated with biostimulant effects, while high levels have been related to inhibitory and cell deathinducing effects, such as those occurring in in-office tooth whitening [38]. PBM stimulates cell growth directly through regulation of the gene expression related to cell proliferation, and indirectly through regulation of genes related to migration and remodelling, DNA synthesis and repair, and cell metabolism. PBM also increases cell proliferation by suppressing cell apoptosis [39], which may explain the reduced expression of the irreversible apoptosis marker in the results of this study when compared to the PC group, leading to a rejection of the H01 hypothesis. In this study, the NC group and PBM showed a statistically significant difference from PC which, in turn, presented caspase-3 immunoexpression. This shows the efficacy of PBM therapy, which obtained results similar to those of the NC group. Benetti et al. (2017) [8] and Dantas et al. (2010) [16] showed that PBM, with specific parameters, may minimize pulp damage caused by whitening.

Casein protein, present in CPP-ACP, can stabilize the

calcium and phosphate ions in the dental enamel, favouring the mineral gain in the demineralized enamel subsurfaces [40]. A comparison between the CPP and NC groups showed no difference in the immunoexpression of apoptosis markers, on the other hand it was statistically significant when compared to the PC, revealing that CPP-ACP was able to inhibit cell apoptosis triggered by HP at 35% after the whitening treatment. The immunoexpression of apoptosis markers is induced by the stress of whitening [41] in the dental pulp, triggered by the mitochondrial pathway [42]. For this route to be inhibited, an agent with direct action on the mitochondrial cells should be present inside the pulp to repair the caspase-3 expression [29]. A previous laboratory study reported the formation of a coating blanket around the enamel prisms whitened and treated with CPP-ACP and smaller space between the hydroxyapatite crystals, with greater mineral deposition on the enamel surface [43], in agreement with the results of this study, demonstrating a protective action of CPP-ACP.

Hydroxyapatite-based materials have remineralizing effects on the surface of altered enamel, capable of forming a thick and homogeneous layer of apatite covering the surface of demineralized enamel [44]. The nanometric spectrum of the hydroxyapatite particle allows the nanoparticle to continuously penetrate the enamel and occupy the sites left by the demineralized enamel crystals [45]. NANO can deposit on the surface and subsurface of the enamel [46], reducing the demineralized enamel's structural defects and the whitening agent's diffusion in dental tissues [47]. The comparison between the control and NANO groups showed no statistically significant difference for the immunoexpression of apoptosis markers, revealing that treatment with NANO was unable to inhibit the formation of apoptotic cells. The hydroxyapatite nanoparticles are similar to the hydroxyapatite crystals of tooth enamel [48], which facilitates their action on the enamel. The results of the immunoexpression of apoptosis markers in this study may be derived from the incomplete obliteration of the dentinal tubules by NANO particles, allowing the diffusion of the whitening agent in dental tissues, leading to apoptotic cell death [49]. There are no clinical trials in the scientific literature evaluating the NANO-based desensitizer with the same objective presented in this study.

Although we have not investigated the sensitivity index reported by patients for the different treatments, presenting a limitation of this study, we suggest that new studies should be conducted evaluating this variable and correlating it with the immunohistochemistry.

CONCLUSION

We can conclude that PBM and CPP-ACP are promising protocols for minimizing pulpal inflammation induced by tooth bleaching.

LIST OF ABBREVIATIONS

HP	=	Hydrogen Peroxide
ROS	=	Reactive Oxygen Species
NC	=	Non-intervention Group

ETHICS APPROVAL AND CONSENT TO PARTICIPATE

The research ethics committee of the Oncological Research Center of the Federal University of Pará reviewed and approved the trial (Approval no.3.507.272).

HUMAN AND ANIMAL RIGHTS

No animals were used in this research. All human research procedures were followed in accordance with the ethical standards of the committee responsible for human experimentation (institutional and national) and with the Helsinki Declaration of 1975, as revised in 2013.

CONSENT FOR PUBLICATION

Written and informed consent was obtained from the participants.

STANDARDS OF REPORTING

CONSORT guidelines were followed.

AVAILABILITY OF DATA AND MATERIALS

The data that support the findings of this study are available from the corresponding author, [C.M.S.], on special request.

FUNDING

This work was supported by the National Council for Scientific and Technological Development and the Federal University of Pará for granting scholarship number (161846/2018-1) for the development of the research.

CONFLICTS OF INTEREST

The authors declare no conflicts of interest, financial or otherwise.

ACKNOWLEDGEMENTS

To the National Council for Scientific and Technological Development (CNPq) and the Federal University of Pará for their support in the development of research.

REFERENCES

 SoutoMaior JR, de Moraes SLD, Lemos CAA, Vasconcelos BCE, Montes MAJR, Pellizzer EP. Effectiveness of light sources on inoffice dental bleaching: A systematic review and meta-analyses. Oper Dent 2019; 44(3): E105-17.

[http://dx.doi.org/10.2341/17-280-L] [PMID: 29893625]

- [2] Molina BN, Ohata G, Genaro LE. Efficacy and adverse effects of dental bleaching in the office-literature review. Biomed J Sci Tech Res 2021; 35: 27628-36.
- [3] Borges AB, Torres CRG, Zanatta RF, Godoy MMM. Influence of bleaching gel peroxide concentration on color and penetration through the tooth structure. J Contemp Dent Pract 2021; 22(5): 479-83. [http://dx.doi.org/10.5005/jp-journals-10024-3023] [PMID: 34318764]
- [4] Cintra LTA, Benetti F, Ferreira LL, et al. Penetration capacity, color alteration and biological response of two in-office bleaching protocols. Braz Dent J 2016; 27(2): 169-75.
- [http://dx.doi.org/10.1590/0103-6440201600329] [PMID: 27058379]
 [5] Van Opdenbosch N, Lamkanfi M. Caspases in cell death, inflammation and disease. Immunity 2019; 50(6): 1352-64.
- [http://dx.doi.org/10.1016/j.immuni.2019.05.020] [PMID: 31216460]
- [6] Soares DGS, Ribeiro APD, Sacono NT, Coldebella CR, Hebling J, de

Souza Costa CA. Transenamel and transdentinal cytotoxicity of carbamide peroxide bleaching gels on odontoblast-like MDPC-23 cells. Int Endod J 2011; 44(2): 116-25. [http://dx.doi.org/10.1111/j.1365-2591.2010.01810.x] [PMID: 210835721

- Silveira PCL, Streck EL, Pinho RA. Evaluation of mitochondrial [7] respiratory chain activity in wound healing by low-level laser therapy. J Photochem Photobiol B 2007; 86(3): 279-82 [http://dx.doi.org/10.1016/j.jphotobiol.2006.10.002] [PMID: 17113781]
- Benetti F, Gomes-Filho JE, Ferreira LL, et al. Hydrogen peroxide [8] induces cell proliferation and apoptosis in pulp of rats after dental bleaching in vivo. Arch Oral Biol 2017; 81: 103-9. [http://dx.doi.org/10.1016/j.archoralbio.2017.04.013] [PMID: 28500951]
- [9] Silva CM, de Lima Gomes YSB, Alexandrino LD, de M Alencar C, Alves EB, Faial KCF. In situ effect of nanohydroxyapatite paste in enamel teeth bleaching. J Contemp Dent Pract 2017; 18(11): 996-1003
- [http://dx.doi.org/10.5005/jp-journals-10024-2164] [PMID: 29109310] [10] Golež A, Frangež I, Cankar K, Frangež HB, Ovsenik M, Nemeth L.
- Effects of low-level light therapy on xerostomia related to hyposalivation: A systematic review and meta-analysis of clinical trials. Lasers Med Sci 2022; 37(2): 745-58. [http://dx.doi.org/10.1007/s10103-021-03392-0] [PMID: 34409539]
- [11] Carneiro AMP, Barros APO, de Oliveira RP, et al. The effect of photobiomodulation using low-level laser therapy on tooth sensitivity after dental bleaching: A systematic review. Lasers Med Sci 2022; 37(7): 2791-804.
- [http://dx.doi.org/10.1007/s10103-022-03578-0] [PMID: 35597839] [12] Kumar A, Goyal A, Gauba K, Kapur A, Singh SK, Mehta SK. An evaluation of remineralised MIH using CPP-ACP and fluoride varnish: An in-situ and in-vitro study. Eur Arch Paediatr Dent 2022; 23(1):
 - 79-87. [http://dx.doi.org/10.1007/s40368-021-00630-5] [PMID: 34057698]
- [13] Nadar B, Yavagal P, Velangi C, Yavagal C, Basavaraj S. Efficacy of casein phosphopeptide-amorphous calcium phosphate varnish in remineralizing white spot lesions: A systematic review and metaanalysis. Dent Res J 2022; 19(1): 48. [http://dx.doi.org/10.4103/1735-3327.346406] [PMID: 35915716]
- [14] Anil A, Ibraheem WI, Meshni AA, Preethanath RS, Anil S. Nano-Hydroxyapatite (nHAp) in the remineralization of early dental caries: A scoping review. Int J Environ Res Public Health 2022; 19(9): 5629. [http://dx.doi.org/10.3390/ijerph19095629] [PMID: 35565022]
- Da Silva RC, De Melo AC, Silva BHR, De Paula BLF, Barros APO, [15] Silveira ADSA. Clinical, randomized, double-blind study on the use of nano-hydroxyapatite and arginine during at-home tooth bleaching. J Clin Diagn Res 2018; 12: 2.
- [16] Dantas MG, Lapaz C, Ferreira VLS. Graduate program in restorative dentistry pulp biology. Braz Oral Res 2010; 24: 460-6. [http://dx.doi.org/10.1590/S1806-83242010000400015] [PMID: 211809691
- [17] Soares DG, Basso FG, Hebling J, de Souza Costa CA. Immediate and late analysis of dental pulp stem cells viability after indirect exposition to alternative in-office bleaching strategies. Clin Oral Investig 2015; 19(5): 1013-20.

[http://dx.doi.org/10.1007/s00784-014-1321-3] [PMID: 25248948]

- [18] Pandis N, Chung B, Scherer RW, Elbourne D, Altman DG. CONSORT 2010 statement: Extension checklist for reporting within person randomised trials. Br J Dermatol 2019; 180(3): 534-52. [http://dx.doi.org/10.1111/bjd.17239] [PMID: 30609010]
- World Medical Association. World Medical Association Declaration [19] of Helsinki: Ethical principles for medical research involving human subjects. JAMA 2013; 310(20): 2191-4. [http://dx.doi.org/10.1001/jama.2013.281053] [PMID: 24141714]
- [20] Pell GJ. Impacted mandibular third molars: Classification and modified techniques for removal. Dent Dig 1995; 39: 330-8.
- [21] Vaz MM, Lopes LG, Cardoso PC, et al. Inflammatory response of human dental pulp to at-home and in-office tooth bleaching. J Appl Oral Sci 2016; 24(5): 509-17. [http://dx.doi.org/10.1590/1678-775720160137] [PMID: 27812622]

[22] Kumamoto H, Kimi K, Ooya K. Immunohistochemical analysis of apoptosis-related factors (Fas, Fas ligand, caspase-3 and singlestranded DNA) in ameloblastomas. J Oral Pathol Med 2001; 30(10): 596-602.

[http://dx.doi.org/10.1034/j.1600-0714.2001.301004.x] [PMID: 11722709]

Landini G, Perryer G. Digital enhancement of haematoxylin- and [23] eosin-stained histological images for red-green colour-blind observers. J Microsc 2009; 234(3): 293-301.

[http://dx.doi.org/10.1111/j.1365-2818.2009.03174.x] [PMID: 19493108]

- Lima LF, Alencar AHGD, Decurcio DDA, et al. Effect of dental [24] bleaching on pulp oxygen saturation in maxillary central incisors-a randomized clinical trial. J Appl Oral Sci 2019; 27: 1-10. [http://dx.doi.org/10.1590/1678-7757-2018-0442]
- Roderjan DA, Stanislawczuk R, Hebling J, Costa CAS, Reis A, [25] Loguercio AD. Response of human pulps to different in-office bleaching techniques: Preliminary findings. Braz Dent J 2015; 26(3): 242-8.

[http://dx.doi.org/10.1590/0103-6440201302282] [PMID: 26200147]

Chen C, Huang X, Zhu W, Ding C, Huang P, Li R. H2O2 gel [26] bleaching induces cytotoxicity and pain conduction in dental pulp stem cells via intracellular reactive oxygen species on enamel/dentin disc. PLoS One 2021; 16(9): e0257221.

[http://dx.doi.org/10.1371/journal.pone.0257221] [PMID: 34506603]

- [27] Llena C, Collado-González M, García-Bernal D, et al. Comparison of diffusion, cytotoxicity and tissue inflammatory reactions of four commercial bleaching products against human dental pulp stem cells. Sci Rep 2019; 9(1): 7743.
- [http://dx.doi.org/10.1038/s41598-019-44223-1] [PMID: 31123303] [28] Soares DG, Gonçalves Basso F, Hebling J, de Souza Costa CA. Effect
- of hydrogen-peroxide-mediated oxidative stress on human dental pulp cells. J Dent 2015; 43(6): 750-6. [http://dx.doi.org/10.1016/j.jdent.2014.12.006] [PMID: 25527247]
- Soares DG, Sacono NT, Ribeiro APD, et al. Pro-inflammatory [29] mediators expression by pulp cells following tooth whitening on restored enamel surface. Braz Dent J 2022; 33(2); 83-90. [http://dx.doi.org/10.1590/0103-6440202204688] [PMID: 35508040]
- [30] de Oliveira Duque CC, Soares DG, Briso ALF, et al. Influence of tooth pigmentation on H2O2 diffusion and its cytotoxicity after inoffice tooth bleaching. Oper Dent 2020; 45(6): 632-42. [http://dx.doi.org/10.2341/19-013-L] [PMID: 32516400]
- Reis-Prado AH, Grossi IR, Chaves HGS, et al. Influence of hydrogen [31] peroxide on mineralization in dental pulp cells: A systematic review. Frontiers in Dental Medicine 2021: 2: 689537. [http://dx.doi.org/10.3389/fdmed.2021.689537]
- [32] Wu T, Li L, Du R, Jiang L, Zhu YQ. Hydrogen peroxide induces apoptosis in human dental pulp cells via caspase-9 dependent pathway. J Endod 2013; 39(9): 1151-5. [http://dx.doi.org/10.1016/j.joen.2013.06.006] [PMID: 23953289]
- [33] Amaroli A, Ravera S, Zekiy A, Benedicenti S, Pasquale C. A narrative review on oral and periodontal bacteria Microbiota photobiomodulation, through visible and near-infrared light: From the origins to modern therapies. Int J Mol Sci 2022; 23(3): 1372. [http://dx.doi.org/10.3390/ijms23031372] [PMID: 35163296]
- [34] Hamblin MR, Liebert A. Photobiomodulation therapy mechanisms beyond cytochrome C oxidase. Photobiomodul Photomed Laser Surg 2022; 40(2): 75-7.

[http://dx.doi.org/10.1089/photob.2021.0119] [PMID: 34818111]

- [35] Oh Y, Nguyen N, Jung HJ, Choe Y, Kim JG. Changes in cytochrome C oxidase redox state and hemoglobin concentration in rat brain during 810 nm irradiation measured by broadband near-infrared spectroscopy. Photobiomodul Photomed Laser Surg 2022; 40(5): 315-24. [http://dx.doi.org/10.1089/photob.2021.0089] [PMID: 35483096]
- [36] Dompe С, Moncrieff L, Matys J, al. et and Photobiomodulation-underlying mechanism clinical applications. J Clin Med 2020; 9(6): 1724. [http://dx.doi.org/10.3390/jcm9061724] [PMID: 32503238]
- [37] Huang YY, Chen ACH, Carroll JD, Hamblin MR. Biphasic dose response in low level light therapy. Dose Response 2009; 7(4): doseresponse 0.

[http://dx.doi.org/10.2203/dose-response.09-027.Hamblin] [PMID: 200116531

- [38] Silva-Costa RSG, Ribeiro AEL, Assunção IV, et al. In-office tooth bleaching with 38% hydrogen peroxide promotes moderate/severe pulp inflammation and production of ll-1β, TNF-β, GPX, FGF-2 and osteocalcin in rats. J Appl Oral Sci 2018; 26: e20170367. [http://dx.doi.org/10.1590/1678-7757-2017-0367] [PMID: 29898175]
- [39] Rocha EA, Alvarez MMP, Pelosine AM, Carrilho MRO, Tersariol ILS, Nascimento FD. Laser photobiomodulation 808 nm: Effects on gene expression in inflammatory and osteogenic biomarkers in human dental pulp stem cells. Front Pharmacol 2022; 12: 782095. [http://dx.doi.org/10.3389/fphar.2021.782095] [PMID: 35111053]

Desensitizing Treatments for Pulp Inflammation

The Open Dentistry Journal, 2023, Volume 17 9

- [40] Tripathi P, Kochhar AS, Mengi R, Gajare SM, Nanda SS, Wani SA. Evaluation of remineralizing capacity of P11-4, CPP-ACP, silver diamine fluoride, and NovaMin: An *in vitro* study. J Contemp Dent Pract 2021; 22(4): 357-60.
- [http://dx.doi.org/10.5005/jp-journals-10024-3024] [PMID: 34267003]
 [41] Min KS, Lee HJ, Kim SH, *et al.* Hydrogen peroxide induces heme oxygenase-1 and dentin sialophosphoprotein mRNA in human nulp
- oxygenase-1 and dentin sialophosphoprotein mRNA in human pulp cells. J Endod 2008; 34(8): 983-9. [http://dx.doi.org/10.1016/j.joen.2008.05.012] [PMID: 18634931]
- [42] Vaseenon S, Srisuwan T, Chattipakorn N, Chattipakorn SC. Lipopolysaccharides and hydrogen peroxide induce contrasting pathological conditions in dental pulpal cells. Int Endod J 2023; 56(2): 179-92.
- [http://dx.doi.org/10.1111/iej.13853] [PMID: 36269677]
 [43] Bayrak S, Tunc ES, Sonmez IS, Egilmez T, Ozmen B. Effects of casein phosphopeptide-amorphous calcium phosphate (CPP-ACP) application on enamel microhardness after bleaching. Am J Dent 2009; 22(6): 393-6.
 [PMID: 20178219]
- [44] Balhuc S, Campian R, Labunet A, Negucioiu M, Buduru S, Kui A. A Dental applications of systems based on hydroxyapatite nanoparticles—an evidence-based update. Crystals 2021; 11(6): 674.

© 2023 The Author(s). Published by Bentham Open.

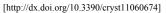

- [45] Gronwald B, Kozłowska L, Kijak K, et al. Nanoparticles in dentistry—current literature review. Coatings 2023; 13(1): 102. [http://dx.doi.org/10.3390/coatings13010102]
- [46] Wakwak M. Biomimetic remineralization with nano-hydroxyapatite treatment of enamel erosion (an *in vitro* study). Al-Azhar J Dent Sci 2021; 24(2): 125-31.

[http://dx.doi.org/10.21608/ajdsm.2020.23266.1141]

[47] Altınışık H, Akgül S, Nezir M, Özcan S, Özyurt E. The effect of inoffice bleaching with different concentrations of hydrogen peroxide on enamel color, roughness, and color stability. Materials 2023; 16(4): 1389.

[http://dx.doi.org/10.3390/ma16041389] [PMID: 36837018]

- [48] Nobre CMG, Pütz N, Hannig M. Adhesion of hydroxyapatite nanoparticles to dental materials under oral conditions. Scanning 2020; 2020: 1-12.
 - [http://dx.doi.org/10.1155/2020/6065739] [PMID: 32454927]
- [49] Yuan P, Shen X, Liu J, et al. Effects of dentifrice containing hydroxyapatite on dentinal tubule occlusion and aqueous hexavalent chromium cations sorption: A preliminary study. PLoS One 2012; 7(12): e45283.

[http://dx.doi.org/10.1371/journal.pone.0045283] [PMID: 23300511]



This is an open access article distributed under the terms of the Creative Commons Attribution 4.0 International Public License (CC-BY 4.0), a copy of which is available at: https://creativecommons.org/licenses/by/4.0/legalcode. This license permits unrestricted use, distribution, and reproduction in any medium, provided the original author and source are credited.